### REVIEW



**Open Access** 

# Clinical applications of exercise stress echocardiography in the treadmill with upright evaluation during and after exercise

Carlos Cotrim<sup>\*</sup>, Isabel João, Paula Fazendas, Ana R Almeida, Luís Lopes, Bruno Stuart, Inês Cruz, Daniel Caldeira, Maria José Loureiro, Gonçalo Morgado and Hélder Pereira

#### Abstract

Exercise stress echocardiography is the most frequently used stress test in our laboratory. Exercise echocardiography is used mainly in the study of patients with coronary artery disease. However, the technique is increasingly being used to study other diseases.

In our centre, we use an original methodology, published by us in 2000, in which we evaluate heart function during exercise in the treadmill. After the exercise, patients are maintained in orthostatic position when appropriate or lying down in left lateral decubitus for further evaluation. Since this method seems to increase the quality and the quantity of information obtained in so many clinical arenas, we now present a detailed review of this methodology and its applications.

**Keywords:** Exercise stress echocardiography, Treadmill, Orthostatic evaluation, Pulmonary hypertension, Mitral stenosis, Intra-ventricular gradients, Athletes, Cardiac X syndrome, Hypertrophic cardiomyopathy, Aortic stenosis

#### Introduction

The high prevalence of coronary artery disease has led to the development of reliable and accessible non-invasive diagnostic techniques. Among these, stress echocardiography has been accepted as a valuable method in the detection of myocardial ischemia [1-8] outweighing the limitations imposed by the widely used treadmill stress test. In our center, stress echocardiography is preferentially performed using a treadmill exercise protocol. Pharmacological stress echocardiography is only used to evaluate myocardial viability, or when patients cannot exercise adequately.

#### Methodology of exercise stress echocardiography *Exercise test in treadmill*

Firstly, patients are questioned about their symptoms, past cardiovascular medical history and risk factors for coronary artery disease. After an explanation and preparation for the procedure by a cardiopulmonary technician, a 12-lead electrocardiogram is obtained. Bruce

Cardiology Department, Garcia de Orta Hospital, Avenida Torrado da Silva, 2805-267 Almada, Portugal

protocol is usually performed. In the assessment of noncoronary artery disease, a modified Bruce protocol is applied for easier evaluation of Doppler parameters rather than the classical Bruce protocol, in some clinical scenarios.

Criteria for test interruption are: fatigue, angina with increasing intensity, dizziness, ST-segment depression greater than 3 mm, complex ventricular arrhythmias, systolic blood pressure greater than 240 mmHg or diastolic blood pressure greater than 130 mmHg or a blood pressure drop greater than 20 mmHg. The test is considered to be positive for myocardial ischemia when STsegment depression occurs, with a horizontal or down sloping displacement greater than 1 mm measured 0.08 seconds after the J point. The ECG exercise treadmill test is considered inconclusive when there are baseline ST-T changes (left bundle branch block, digitalis effect, left ventricular hypertrophy) or when the patient does not reach 85% of the theoretical maximum ageadjusted heart rate. The exam is negative for myocardial ischemia when the patient's heart rate exceeds 85% of the theoretical maximum age-adjusted heart rate without the previously mentioned changes.



© 2013 Cotrim et al; licensee BioMed Central Ltd. This is an Open Access article distributed under the terms of the Creative Commons Attribution License (http://creativecommons.org/licenses/by/2.0), which permits unrestricted use, distribution, and reproduction in any medium, provided the original work is properly cited.

<sup>\*</sup> Correspondence: carlosadcotrim@hotmail.com

#### Exercise stress echocardiography

Exercise stress echocardiography is performed in our center since 1996. This method allows the evaluation of cardiac function, rather than electrical activity, during exercise. Peteiro et al. have firstly published imaging acquisition during exercise in 1999 [6] and one year after we published a detailful methodology article[7] and most recently other centers have also described it [8,9].

Basically, before starting the exercise test, a baseline echocardiogram is performed in the left lateral decubitus position (Figure 1) for initial assessment, with 2D and M-mode image acquisition in at least four planes: parasternal long axis, parasternal short axis, apical four-chamber and apical two-chamber; with Doppler parameters being evaluated and stored according to the patient's disease. These were re-evaluated if possible during the first minute before starting the exercise stress treadmill test in the standing position.

In our center, 2D echocardiography is also performed in the standing position throughout the exercise test (Figure 2, see Additional file 1 and 2) with image acquisition at exercise peak.

After stopping the exercise test the patient is quickly placed in the left lateral decubitus position and images are again acquired in the previously referred planes (Additional file 3). In some circumstances, for example for the detection and evaluation of intra-ventricular gradients in hypertrophic cardiomyopathy, the patient is kept upright after finishing the stress test and echocardiogram carried out at this position. As for the evaluation of left ventricular regional wall motion abnormalities, we use the American Society of Echocardiography model that divides the left ventricle into 16 segments [10]. Ischemic changes are considered when segments develop hypokinesia,

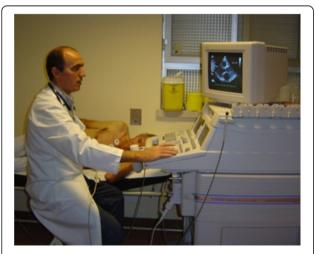

**Figure 1** Echocardiographic data acquisition with the patient in left lateral decubitus before exercise.

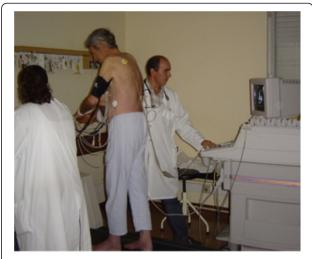

**Figure 2** Echocardiographic data acquisition with the patient in orthostatic position during exercise in treadmill.

akinesia or dyskinesia. Nevertheless, when an akinetic segment becomes dyskinetic it is not considered to be ischemic.

The studies with the method were approved by the Ethics Committe at Garcia de Orta Hospital.

## Applications of exercise stress echocardiography *lschemia detection*

Stress echocardiography has demonstrated great utility in ischemia detection because of its high sensitivity and specificity [7,11-14] both in patients without a history of prior intervention and in those previously submitted to percutaneous coronary intervention [15] or coronary artery bypass graft surgery [16]. Females have a higher rate of false-positive results with exercise electrocardiographic testing. In this population, stress echocardiography demonstrated to be an accurate method for ischemia detection [17]. In patients with left ventricular hypertrophy, stress echocardiography has a sensitivity of 84% and a specificity of 75% in the detection of ischemia [18], justifying its use in clinical practice. Detection of ischemia with exercise electrocardiographic testing is limited in patients with left bundle bunch block. Exercise stress echocardiography may also face some limitations in these patients because of the paradoxical motion of the inter-ventricular septum. In a series of 30 patients with left bundle branch block (LBBB), Pellika and colleagues showed that exercise stress echocardiography had 60% sensitivity in ischemia detection, compared to 88% sensitivity with dobutamine stress echocardiography [19]. Other authors evaluated 35 patients with LBBB, using treadmill exercise stress echocardiography found higher sensitivity (76%), with specificity and accuracy of 83% and 80%, respectively [20]. This topic was also addressed in a meta-analysis which revealed that exercise

ECG and myocardial perfusion imaging had the highest sensitivity, while stress echocardiography had the highest specificity, on ischemia detection in patients with LBBB [21]. The prognostic accuracy of myocardial perfusion and stress echocardiography appeared similar. Although our conclusions are based in a small sample study, dobutamine stress echocardiography is preferred to exercise stress echocardiography in this subgroup of patients in our center. Detection of ischemia, as well as its magnitude, has obvious prognostic implications. In a study with more than 500 patients [22], Marwick demonstrated that the use of stress echocardiography to detect ischemia provides additional prognostic information. The comparative advantage of exercise echocardiography with image acquisition during treadmill exercise was clearly demonstrated by Peteiro [23,24], who showed an increased diagnostic accuracy with this methodology compared with evaluation only before and after exercise. His results confirm our preliminary results from a previous small study [25]. In comparison with other widely available imaging techniques, exercise stress echocardiography has many advantages. These include greater safety, with only one adverse event in every 7000 exams, when compared to one adverse event in every 700 dobutamine stress echocardiograms [26]. This was addressed by the international practice guidelines [27], that reserve drug-induced stress echocardiography for those unable to perform an exercise stress test. Another advantage of exercise stress echocardiography is the radiation-free nature.

#### Evaluation of patients with suspected or confirmed pulmonary hypertension including patients with mitral stenosis

Evaluating pulmonary artery systolic pressure at rest using echocardiography is common practice and of considerable clinical importance [28]. A diagnosis of pulmonary arterial hypertension was based on a mean pulmonary artery pressure of >25 mmHg at rest or >30 mmHg during exercise [29]. Although routine assessment is generally carried out only at rest, the clinical importance of determining pulmonary artery systolic pressure during exercise has been demonstrated in various clinical conditions, particularly in mitral stenosis [30-33], mitral regurgitation [34] and rheumatologic disease [35]. Our group has published a study with patients having mitral stenosis. We assessed the right ventricle-right atrium (RV-RA) gradient using continuous wave Doppler in four stages: 1) left lateral decubitus before exercise testing; 2) in standing position; 3) at peak workload before termination of the test; 4) in the first 60 seconds of the recovery period in left lateral decubitus (Figure 3). The mean gradient between the left atrium and left ventricle was also determined at the different stages of the test in patients with mitral stenosis (Figure 4) (Additional file 4). We compared the variation of the gradient values between right ventricle and right atrium obtained at peak workload with those obtained only in the immediate recovery period. In this group of 56 patients with mitral stenosis, the decision to treat based on pulmonary artery systolic pressure

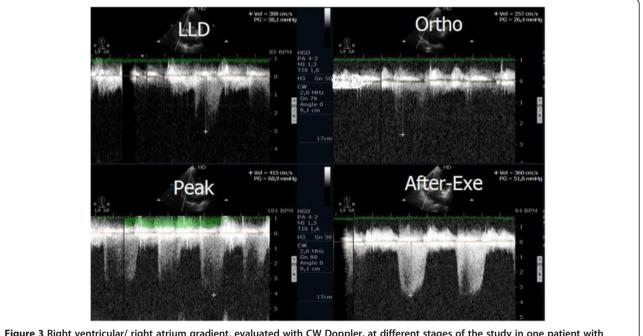

Figure 3 Right ventricular/ right atrium gradient, evaluated with CW Doppler, at different stages of the study in one patient with mitral stenosis.

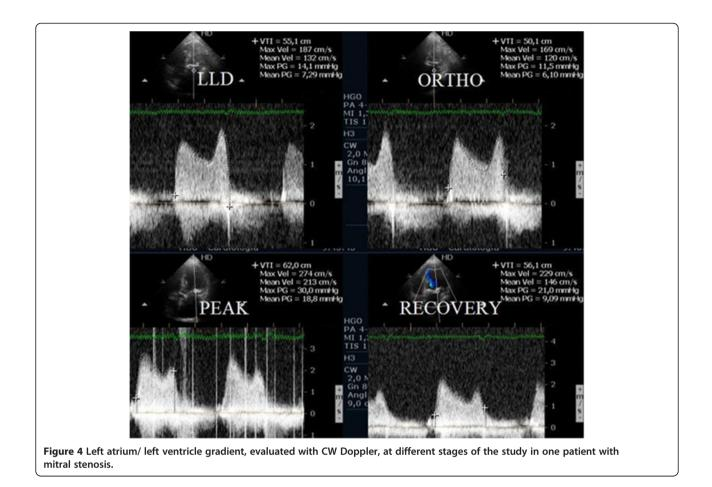

of >60 mmHg determined by peak work load gradients between right ventricle and right atrium [30,36] resulted in a positive net reclassification of 10 patients (18% of those with this pathology). These patients would have continued with medical therapy if the decision had been based on the values obtained during the recovery period, although peak overload RV-RA gradient measurement led to valvuloplasty or valve replacement referral. The results obtained for left atrium/left ventricle gradient influenced clinical decisions in three patients only, in whom no RV-RA gradient was detected at peak workload.

The same methodology was used to decide whether to refer 42 patients with systemic sclerosis for right heart catheterization. Results pointed that a significantly increase of peak workload RV-RA gradient resulted in 13 more patients (30% of those with this pathology) being referred for this procedure compared to a strategy that considers gradient values obtained only during the recovery period.

In patients with previous history of pulmonary thromboembolism, with mild or moderate pulmonary hypertension or with unclear cause for symptoms, performing exercise stress echocardiography may help in clinical evaluation and decision. We have published two case reports that highlight such importance, as exercise test may unmask right ventricular dilation, with baseline and post-exercise echocardiography without chamber dilation (Figure 5 and Additional files 5, 6, 7) [37,38]. After further evaluations these two patients have been submitted to pulmonary thromboendarterectomy. These cases underline the clinical value of echocardiographic evaluation also during exercise.

In patients with severe pulmonary hypertension (PH), exercise echocardiography may improve our knowledge of PH pathophysiology [39]. In this setting RV-RA gradients did not decrease in the standing position and rose significantly with orthostatic isotonic exercise during exercise. Pulmonary artery systolic pressure reaches suprasystemic values, stroke volume and systolic blood pressure did not rise during exercise in patients with severe pulmonary hypertension. Patients with a decrease in stroke volume had worse clinical evolution [39].

RV-RA gradients may be underestimated in patients whose acoustic windows pose difficulties to obtain adequate tricuspid regurgitation Doppler signals. The use of air-blood-saline contrast during exercise has led to improvement of Doppler signal in several clinical contexts

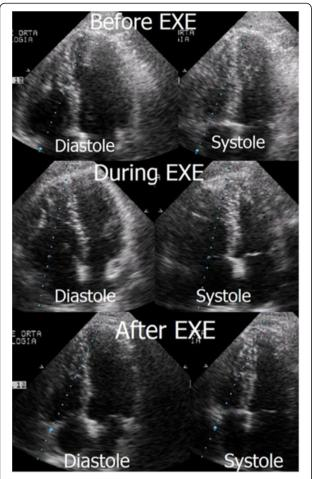

**Figure 5** Apical four chamber view before, during, and after exercise with right ventricle dilatation only visible during exercise.

(Figure 6) [40]. Therefore, the use of contrast should probably be limited to the patients with very poor tricuspid regurgitation jet signal, to obviate the apparently high number of false positives results that we found. The contrast increased Doppler signal, in patients with previous optimal regurgitant jet signal, can significantly increase RV-RA gradient to values greater than 40 mmHg, without a clear clinical meaning. Thus, contrast should be used as an aid to obtain a measurable RV-RA gradient, but should not be used routinely in all patients submitted to this exam.

#### Intra-ventricular obstruction induced by exercise in athletes with "positive screening" in medical evaluation for sports practice

The development of intra-ventricular gradients (IVG) during exercise is rare, and it usually occurs in association with left ventricular hypertrophy [41,42]. The development of significant IVG during exercise has been anecdotically described in athletes [43-45], but the

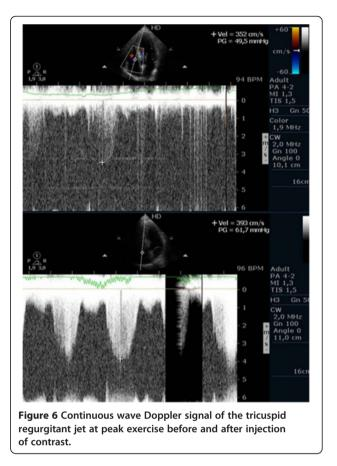

clinical impact of this observation and the most appropriate exercise technique (upright vs. semi supine) to provoke IVG remains unknown. Supine position is less technically demanding but also less physiological than upright exercise. Treadmill exercise stress echocardiography is usually, performed in the post-exercise phase with the patient in the supine position. In our center, the echocardiography is performed in the orthostatic position during all the stages of the exercise test [7].

It should also be noted that in normal daily life, after exercise, athletes do not assume supine position, in opposition to the post-exercise evaluation done in most of other centers. Such serial measures in upstanding position (at peak overload and after exercise) were emphasized in a study enrolling 139 young athletes (mean age 22 years; 135 amateur and 4 professional) with positive screening according to the European Society of Cardiology guidelines [46], with a normal echocardiogram at rest without left ventricular hypertrophy or significant valve disease [47]. One hundred and twelve (81%) had symptoms (chest pain, dizziness or syncope) or positive exercise ECG (electrocardiogram) treadmill testing (11 athletes). Regarding the 27 asymptomatic athletes: four had family history of sudden death, three had mild mitral valve prolapse without mitral regurgitation, 18 had

ECG repolarization abnormalities and three had ventricular premature beats on the ECG.

About 37,4% of the athletes (52 athletes) developed IVG (greater than 50 mmHg) and 62.6% (87) did not develop IVG (greater than 50 mmHg).

Among those who developed IVG, 63% (23 athletes) developed systolic anterior movement of mitral valve (SAM) (Figure 7, Additional file 8) associated to a significant IVG during exercise (Figure 7, Additional file 9). IVG was present in all athletes at recovery in orthostatic position. Remarkably, in 7 of these IVG was only present at this stage.

It has long been known that small magnitude intraventricular gradients are a common phenomenon. Three mechanisms have been proposed [48] to explain the circumstances when they significantly increase during exercise: 1) increase in non-obstructive physiological gradients; 2) end-systolic obstruction secondary to ventricular mid-cavity obliteration; and 3) mid-systolic obstruction caused by SAM of the mitral valve restricting ejection. However, SAM usually occurs when there is some change of the ventricular chamber geometry or in the mitral valve apparatus. This was not the case of our athletes, although it has been demonstrated that intraventricular gradients can be caused by manoeuvres that change loading conditions in structurally normal hearts [49], such as those that occur during competitive sport practice.

Sudden death in young athletes has been thoroughly studied, and there is an agreement that the most frequent causes are hereditary or congenital [50]. However, in some of the series [51], around 30% of autopsy studies show no abnormality, which suggests that the standard screening programs are failing to prevent sudden death. The morphological study of the hearts of the patients included in our study revealed no abnormalities [47]. The phenomenon that we detected before, during and after exercise testing, in orthostatic position – intraventricular gradient associated with mitral valve SAM at peak and after exercise – could well have been responsible for the positive screening in the athletes from this group.

The medical examination of these athletes was carried out mostly because of symptoms arising from strenuous exercise. Symptoms were not reproduced during exercise in most of the athletes, however possible symptom-related cardiac function abnormalities were observed [42-45]. These were more common during and after exercise in orthostatic position (41 and 52 athletes, respectively), however there were a few athletes whose abnormalities were present before exercise (2 athletes). This phenomenon is not amongst the diagnoses that contraindicate participation in competitive sport, according to the recommendations of the 36<sup>th</sup> Bethesda conference [52] and the European Society of Cardiology [46]. However, it is possible that the phenomenon described in these athletes could be amongst the causes of sudden death in cases where anatomopathological examination reveals no abnormalities, and we accordingly referred them for assessment to a sports medicine centre. In our opinion, the cases described, in which significant abnormalities in cardiac function were found before, during, and more clearly after exercise in orthostatic position, suggest that this methodology, may be useful, if applied to the athletes that have symptoms related to exercise but no structural abnormalities. We should note that this phenomenon has been almost excluded to be a normal response to exercise in healthy adults [53,54]. The results of our study [47]

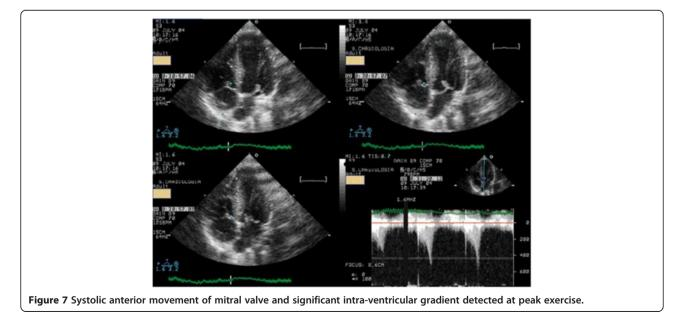

contribute to the importance that the literature begins to attribute to the search of intra-ventricular gradients, as a possible cause of symptoms related to effort in athletes and also in paediatric population [55,56].

The possible association between the development of IVG during exercise and symptoms was described before [42-46,57,58] and our results seams to reinforce this association.

#### The orthostatic factor

The occurrence of intra-ventricular gradients during exercise in symptomatic athletes is a frequent finding. The cases that we presented more recently have the particularity that the recovery has been done in orthostatic position – as it happens in the daily activities of athletes – and the gradients were similar to those in patients with hypertrophic cardiomyopathy that we studied before [59].

For the very first time, in two athletes, we also described the possibility that individuals without left ventricular hypertrophy develop intra-ventricular gradients when in orthostatic position before exercise, as was described before in hypertrophic cardiomyopathy patients [59]. In the beginning of exercise (Figure 8) the gradient initially decreased, possibly because the contracting lower limbs muscles increased preload significantly. The orthostatism after exercise causes a greater decrease in preload than compared to the supine position (Figure 9) [7]. This is most probable cause of the IVG increase in most of the athletes and may explain the orthostatic recovery IVG documented in 7 athletes. Nevertheless we cannot forget that other factors such dehydration during sports practice, increase the risk of significant IVG. Thus, continuous wave Doppler constitutes a new step in the use of stress echocardiography as a diagnostic tool, beyond the common indications such as coronary heart disease [60], and includes the use of a new stressor: orthostatism [47,59].

Therefore, we suggest that exercise stress echocardiography, with evaluation in upright position before, during and after exercise, should be part of a new diagnostic algorithm whenever athletes have positive screening on medical evaluation, particularly those with symptoms.

#### Monitoring the use of beta blockers

Most of the athletes evaluated in the previous study have been treated with beta blockers by their assistant physicians. We conducted an open-label, prospective, nonrandomized study to provide proof of concept that exercise stress echocardiogram can be a guide to tailored treatment in athletes with positive screening [61] and that develop IVG and mitral valve SAM on exertion. We evaluated 52 athletes that developed IVG and 35 (32 had exerciserelated symptoms or positive exercise electrocardiography) repeated the exercise stress echocardiogram under treatment with ß blockers Thirty athletes (85%) showed improvement with a significant reduction of IVG and of the prevalence of SAM were shown (Figure 10). These changes were associated to a significant reduction in heart rate at peak exercise. We concluded that athletes with positive screening - mostly by symptoms - for sports practice and IVG on exertion, treatment with oral ß blockers prevented the occurrence of IVG and SAM or significantly reduced its magnitude.

Exercise echocardiography provides a useful tool to identify athletes with positive screening and normal rest

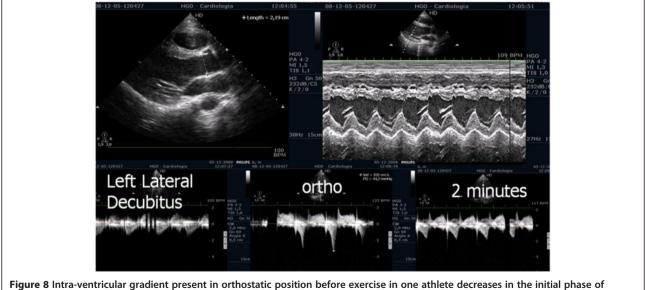

Figure 8 Intra-ventricular gradient present in orthostatic position before exercise in one athlete decreases in the initial phase of exercise test.

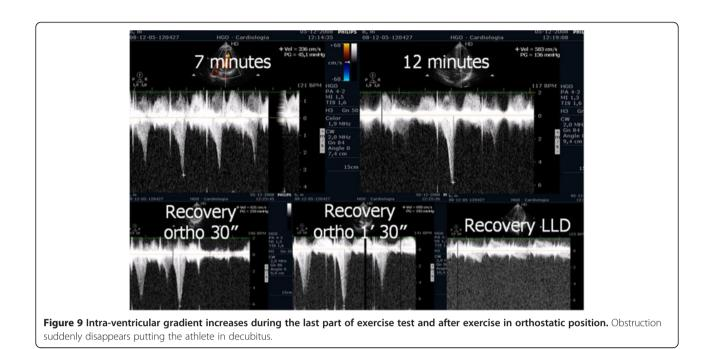

echocardiogram who may benefit from beta-blocker therapy. This has also been observed by other authors [62].

### Intra-ventricular gradients in patients with cardiac X syndrome

The development of IVG during dobutamine stress echocardiography has been largely reported and this finding is commonly associated with symptoms during stress [63,64]. The occurrence of IVG during exercise stress echocardiography is rarely found [41]. In a group of 10 patients who developed IVG during dobutamine stress echocardiography, we performed exercise stress echocardiography and we found a small magnitude IVG in only one of them [65]. But in a 23 years old male,

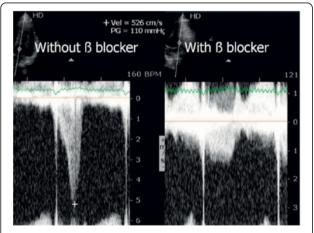

**Figure 10** IVG in one athlete assessed before and during beta blocker therapy.

with a positive treadmill test, a structurally normal heart and normal coronary angiography, an exercise stress echocardiography was performed and during the study we unexpectedly detected a 102 mmHg intra-ventricular gradient (Additional file 9) [43] and systolic anterior movement of the mitral valve (Additional file 8). A similar case has been reported previously [42] and treated successfully with beta-blockers. After our first case, published in 2002 [43], we have conducted one large study assess intra-ventricular gradients during exercise to stress echocardiography in patients with angina, positive stress electrocardiography, normal coronary arteries, and normal echocardiogram (cardiac X syndrome) [66]. We enrolled 91 patients (48.3% women), with angina, positive exercise ECG treadmill testing (four patients had ischemia detected in a myocardial perfusion study), normal rest echocardiogram with left ventricular hypertrophy, and absence of coronary artery disease after coronary angiography procedure.

Thirty-three patients (36%) developed IVG (Figure 7e Additional 9). In these patients, IVG at peak exercise was  $86 \pm 34$  mmHg (30 to 165 mmHg) and 23 pts (70%) developed SAM (Figure 7, Additional file 8) during exercise, associated with IVG. No patient developed segmental wall abnormalities. The results of our study, in which 36% of the patients with normal coronary angiogram and positive treadmill exercise test developed significant intra-ventricular gradients, suggest that ST-segment depression may be related with the development of IVG during exercise, which is possibly involved in the genesis of electrocardiographic changes. The possible association between cardiac X syndrome and IVG during exercise was described before [57,58], however the inclusion of patients more prone to develop IVG such as hypertensive ones with left ventricular hypertrophy limits their findings [41].

The full-length of exercise imaging as mentioned before may have contributed to the high number of patients that developed SAM of the mitral valve in association with IVG, compared to other authors' data [57,58] (Additional file 1 and 2) [7]. It could have also contributed to the increased magnitude of the IVG.

We concluded that a significant proportion of patients with cardiac X syndrome develop significant intraventricular gradients during exercise. The authors believe that this phenomenon may constitute a new entity, that might explain a proportion of the heterogeneous group of patients with angina, ST-depression during treadmill exercise test and normal coronary angiography. Exercise stress echocardiography may provide additional information whenever patients fulfil criteria of cardiac X syndrome.

#### Evaluation of patients with hypertrophic cardiomyopathy

Left ventricular outflow tract obstruction is the major cause of symptoms in hypertrophic cardiomyopathy (HCM) and it has been associated to worse prognosis [67]. It is present in one-third of the patients at rest while the remaining twothirds can be provoked [68,69], nevertheless the best stress protocol is still yet to be defined. In our center, exercise echocardiography with image acquisition during treadmill exercise (considered to reflect exercise during daily activities) is commonly used in the evaluation of patients with HCM, enabling assessment of outflow gradient during physiologic exercise [7]. In these patients LVOT gradients increased in from supine to orthostatic position, and continued to augment at peak exercise, however after exercise the gradient decreased rapidly when measured in left lateral decubitus; the assessment of intra-ventricular gradient in recovery period in supine position probably does not reflect changes occurring immediately after effort [70] or the pathophysiology of this condition [68,69,71]. In a case report we stated that in one patient with HCM, the intraventricular gradient continued to increase if we maintained the patient in orthostatic position after exercise (Figure 11) (Additional files 10 and 11). Taking this into account, we performed a pilot study in 17 patients with HCM (11 with gradient above 30 mmHg under resting conditions) to determine the impact of orthostatism in the development of IVG in HCM [59]. Three patients without resting obstruction developed a significant intra-ventricular gradient during exercise; one patient only developed such a gradient in the recovery period in orthostatic position (Figure 12); two patients had neither resting nor exercise-induced obstruction. All patients with obstructive HCM increased IVG in orthostatic recovery. These results are different from those observed in our initial study [68] and from other studies in which the patients assume the supine position immediately after exercise [9,72-76]. We have most recently expanded this observation to a cohort of 51 non-obstructive HCM patients, where similar results were obtained. The importance of orthostatic position in this particular group of patients as an additional and new stressor has also been underlined by other investigators [77-83]. All that considered this method may enhance the ability to evaluate patients with HCM and understand the mechanisms of symptoms. Laying the patients in supine position after any type of exercise may be meaningless from the clinical point

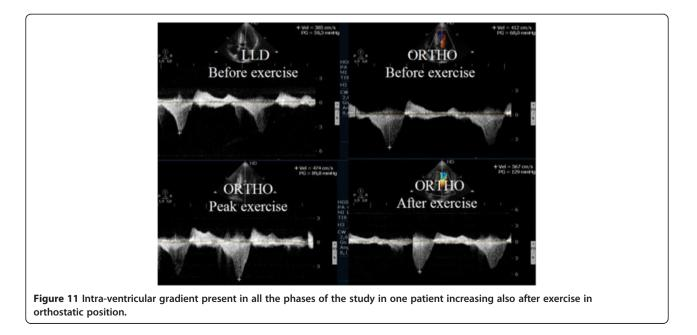



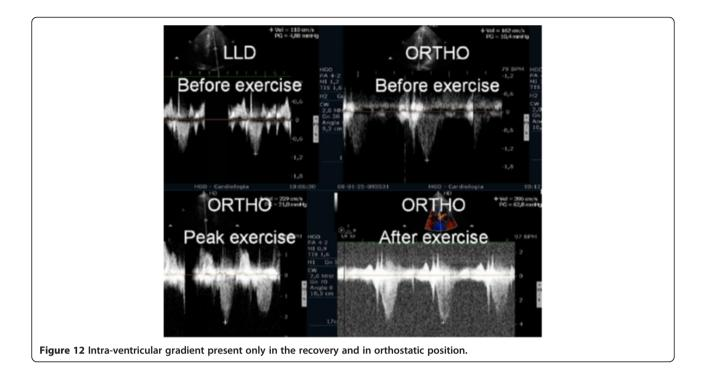

of view, because this does not happen in real life. Future guidelines should clearly recommend a single methodology to be employed.

#### **Aortic stenosis**

A considerable proportion of the recommendations in the guidelines of valvular heart disease management have low levels of evidence, highlighting the need for further clinical investigation in this area [31]. In valvular heart disease, exercise testing is preferred over pharmacological stress

because it provides insights regarding exercise related symptoms and blood pressure responses [36]. Supine bicycle exercise is recommended because Doppler information can be obtained during the different stages of exercise [27], rather than post-treadmill imaging, when there are substantial and rapid changes in heart rate and loading conditions. In our center we perform echocardiography during exercise in the treadmill (Additional files 1 and 2 and 4) as Peteiro group also does [7,8,84,85]. Supine exercise is not as physiologic as treadmill exercise, the

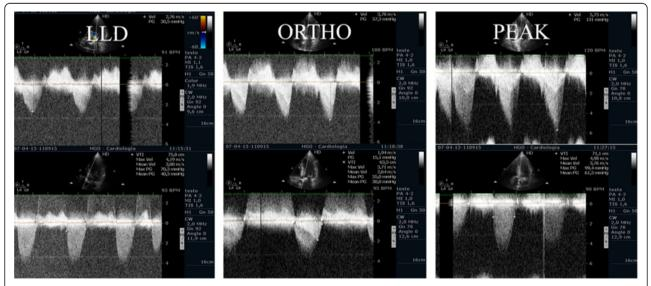

Figure 13 Intra-ventricular gradient present in all the phases of the study in one patient with symptomatic aortic stenosis increasing also after exercise in orthostatic position.

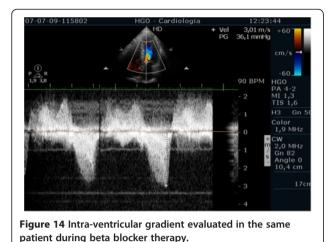

equipment is not as widely available as the treadmill and the maximum VO2 attained is at least 10% lower with bicycle [86]. We use exercise stress echocardiography in the evaluation of patients with asymptomatic moderate and severe aortic stenosis. Following the literature [36,87-89], patients with an increase of 20 mmHg in the aortic mean gradient may be considered for surgery referral. The guidelines of European Society of Cardiology [31] on valve pathology consider that exercise echocardiography has the potential to give prognostic information but is not recommended because is not widely accessible, could be technically demanding, and requires specific expertise. About a third of the asymptomatic patients with severe aortic stenosis submitted to exercise test are symptomatic and to the best of our knowledge complications did not occur in this group of patients [87-90]. In our centre we perform exercise stress echocardiography in selected symptomatic patients to better clarify the mechanism of symptoms. As an example, we have published the case of a symptomatic patient in which the symptoms were probably due to the development of an significant intraventricular gradient [91], (Figure 13) due to SAM of mitral valve (Additional file 12) and was then treated with beta blocker and then become asymptomatic (Figure 14). This kind of patients with severe aortic stenosis in which proof is done that the symptoms have another cause should possibly be better labelled as patients with hemodinamicaly severe aortic stenosis with symptoms caused by other mechanisms.

#### Limitations of the methodology

The development of a new stress echocardiography protocol should be accomplished by a multicentric validation study. In our center we established that autonomous practice of exercise stress echocardiography need at least 100 supervised exams. Our results were reassuring for the benefits and advantages of exercise stress echocardiography at least in the search for intraventricular gradients on HCM, in athletes with positive screening in medical evaluation for sports practice and in patients with X syndrome. Nevertheless, further studies are needed to evaluate in a powered sample size the value added of this new method in different conditions.

#### Conclusions

The low cost, safety, diagnostic accuracy, possibility of evaluation of functional capacity and lack of radiation should make exercise stress echocardiography a first line procedure for patients with suspected or confirmed coronary artery disease. The possibility of evaluation of Doppler data during and after exercise, including in orthostatic position if appropriate, with the extraordinary amount of information that can be obtained, makes its use imperative in patients with hypertrophic cardiomyopathy, in athletes, in syndrome X patients, in patients with pulmonary hypertension and in patients with valve disease.

#### Consent

Written informed consent was obtained from the patients for the publication of this report and any accompanying images.

#### **Additional files**

Additional file 1: Echocardiographic evaluation during exercise. Video, showing how the echocardiogram is done during exercise.

Additional file 2: Echocardiographic evaluation during exercise. Video, showing how the echocardiogram is done with particular focus on hand positioning with cubital border attached to the patient thorax.

Additional file 3: Positioning the patient in left lateral decubitus after exercise. Video, showing how the echocardiogram is delayed to put the patient in left lateral decubitus.

Additional file 4: Images obtained during exercise test in one patient with mitral stenosis. Images obtained during the exam. Mitral flow is easily observed during exercise echo.

Additional file 5: Echocardiographic images obtained before exercise in one patient with thromboembolic pulmonary disease. Apical four chamber view obtained in apical window before exercise where we can see normal dimension of right ventricle.

Additional file 6: Echocardiographic images obtained during exercise in one patient with thromboembolic pulmonary disease. Apical four chamber view obtained in apical window during exercise where we can see dilatation of right ventricle.

Additional file 7: Echocardiographic images obtained after exercise in one patient with thromboembolic pulmonary disease. Apical four chamber view obtained in apical window after exercise where we can see again normal dimension of right ventricle.

Additional file 8: Echocardiographic two dimensional images obtained during exercise. Apical four chamber view obtained in apical window during the final phase of exercise containing two dimensional data with SAM of mitral valve. Additional file 9: Echocardiographic continuous Doppler images obtained during exercise. Intra-ventricular gradient evaluated continuously in one athlete with symptoms.

Additional file 10: Echocardiographic images obtained before exercise in one patient with non-obstructive hypertrophic cardiomyopathy. Apical four chamber view obtained in apical window before exercise in one patient with non obstructive HCM containing two dimensional data (with SAM).

Additional file 11: Echocardiographic images obtained after exercise in the same patient in orthostatic position. Apical four chamber view obtained in apical window after exercise in the same patient with SAM causing severe obstruction.

Additional file 12: Echocardiographic images obtained during exercise in one symptomatic patient with aortic stenosis. Apical four chamber view obtained in apical window during the final phase of exercise containing two dimensional data (with SAM).

#### Abbreviations

IVG: Intra-ventricular gradients; ECG: Electrocardiogram; SAM: Systolic anterior movement; LVOT: Left ventricular outflow tract; HCM: Hypertrophic cardiomyopathy; VO2: Oxygen consumption; RV-RA: Right ventricle-right atrium; PH: Pulmonary hypertension.

#### **Competing interests**

The authors declare that they have no competing interests.

#### Authors' contributions

CC reviewed literature and wrote the manuscript, performed exercise echocardiography with the method described in the article. JJ, PF, ARA, LL performed exercise echocardiography with the method described in the article, participated in drafting the article, and revised the manuscript for important intellectual content. BS, IC, DC, GM, MJL, HP participated in drafting the article, and revised the manuscript for important intellectual content. All authors read and approved the final manuscript.

#### Received: 26 March 2013 Accepted: 17 June 2013 Published: 22 July 2013

#### References

- Wann LS, Faris JV, Childres RH, Dillon JC, Weyman AE, Feigenbaum H: Exercise cross-sectorial echocardiography in ischemic heart disease. *Circulation* 1979, 60:1300–1308.
- Roger VL, Pellika PA, Oh JK, Miller FA, Sewward JB, Tajik AJ: Stress echocardiography. Part I. Exercise echocardiography: techniques, implementation, clinical applications, and correlations. *Mayo Clin Proc* 1995, 70:5–15.
- Crouse LJ, Kramer PH: Exercise echocardiography: coming of age. J Am Coll Cardiol 1994, 24:115–116.
- Armstrong WF: Exercise echocardiography: phase II, convincing the sceptics. J Am Coll Cardiol 1992, 19:82–83.
- Medical Advisory Secretariat: Stress echocardiography for the diagnosis of coronary artery disease: an evidence-based analysis. Ont Health Technol Assess Ser 2010, 10(9):1–61.
- Peteiro J, Fabregas R, Montserrat L, Martinez D, Castro-Beiras A: Comparison of treadmill exercise echocardiography before and after exercise in the evaluation of patients with known or suspected coronary artery disease. J Am Soc Echocardioar 1999 Dec, 12(12):1073–1079.
- Cotrim C, Carrageta M: Stress-exercise echocardiography. Rev Port Cardiol 2000, 19(3):345–350.
- Peteiro J, Bouzas-Mosqueras A: Exercise echocardiography. World J Cardiol 2010, 2(8):223–232.
- Dimitrow PP, Bober M, Michalowska J, Sorysz D: Left ventricular outflow tract gradient provoked by upright position or exercise in treated patients with hypertrophic cardiomyopathy without obstruction at rest. *Echocardiography* 2009, 5:513–520.
- Schiller NB, Shah PM, Crawford M, De Maria A, Devereux R, Feigenbaum H, et al: Recommendations for quantitation of the left ventricle by two dimensional echocardiography. J am Soc Echocardiography 1989, 2:358–367.

- Armstrong WF: Stress echocardiography: diagnostic, prognostic and management tool for the 1990s. Echocardiography 1992, 9(1):71.
- Marwick TH, Nemec JJ, Paskhow FJ, Stewart WJ, Salcedo EE: Accuracy and limitations of exercise echocardiography in a routine clinical setting. J Am Coll Cardiol 1992, 19(1):74–81.
- Marwick TH, Nemec JJ, Stewart WJ, Salcedo EE: Diagnosis of coronary artery disease using exercise echocardiography and positron emission tomography: comparison and analysis of discrepant results. J Am Soc Echocardiogr 1992, 5(3):231–238.
- Olmos LI, Dakik H, Gordon R, Dunn JK, Verani MS, Quiñones MA, Zoghbi WA: Long-term prognostic value of exercise echocardiography compared with exercise 201Tl, ECG, and clinical variables in patients evaluated for coronary artery disease. *Circulation* 1998, 98(24):2679–2686.
- 15. Crouse LJ, Kramer PH: *Exercise echocardiography*. Mount Kisko, NY: Futura Publishing Co, Inc; 1992.
- Crouse LJ, Vacek JL, Brauchamp GD, Porter CB, Rosemond H, Kramer P: Exercise echocardiography after coronary bypass grafting. Am J Cardiol 1992, 70:572–576.
- Marwick TH, Anderson T, Williams MJ, Haluska B, Melin JA, Pashkow F, Thomas JD: Exercise Echocardiography is an accurate and cost- efficient technique for detection of coronary artery disease in woman. J Am Coll Cardiol 1995, 26:335–341.
- Yacoub AS, Wiet SP, Sehgal R: Exercise and dobutamine stress echocardiography in patients with left ventricular hypertrophy and suspected coronary artery disease. J Am Coll Cardiol 1994, 1A:484.
- Pellika P, Roger VL, Oh JK, Seward JB: Accuracy of stress echocardiography in patients with left bundle branch block. J Am Coll Cardiol 1993, 21:1–557.
- Peteiro J, Monserrat L, Martinez D, Castro-Beiras A: Accuracy of exercise echocardiography to detect coronary artery disease in left bundle branch block unassociated with either acute or healed myocardial infarction. Am J Cardiol 2000, 85(7):890–893.
- 21. Biagini E, Shaw LJ, Poldermans D, *et al*: Accuracy of non-invasive techniques for diagnosis of coronary artery disease and prediction of cardiac events in patients with left bundle branch block: a meta-analysis. *Eur J Nucl Med Mol Imaging* 2006, **33**:1442–1451.
- Marwick TH, Metha R, Arheart K, Lauer MS: Use of exercise echocardiography echocardiography for prognostic evaluation of patients with known or suspected coronary artery disease. J Am Coll Cardiol 1997, 30:83–90.
- Peteiro J, Garrido I, Monserrat L, Aldama G, Galviño R, Castro-Beiras A: Comparison of peak and posexercise treadmill echocardiography with the use of continuous harmonic imaging acquisition. J Am Soc Echocardiogr 2004, 17:1044–1049.
- Peteiro J, Bouzas Mosquera A, Broullón FJ, Garcia-Campos A, Pazos P, Castro BA: Prognostic value of peak and pos-exercise treadmill exercise echocardiography in patients with known or suspected coronary artery disease. Eur Heart J 2010, 31:187–195.
- Cotrim C, Martins S, Soares RM, Ferreira M, Branco L, Salomão S, Antunes AM: Advantages of image acquisition during effort in exercise echocardiography. A Jrnl of CV Ultrasound & Allied Tech. 1998, 15:52.
- Varga A, Garcia MA, Picano E: Safety of stress echocardiography (from the International Stress Echo Complication Registry). Am J Cardiol 2006, 98:541–543.
- Sicari R, Nihoyannopoulos P, Evangelista A, Kasprzak J, Lancelloti P, Poldermans D, Voigt JU, Zamorano JL: Stress Echocardiography Expert Consensus Statement-Executive Summary: European Association of Echocardiography (EAE) (a registered branch of the ESC). Eur Heart J 2009, 30:278–289.
- Bossone E, Bodini BD, Mazza A, Allegra L: Pulmonary arterial hypertension. The key role of echocardiography. *Chest* 2005, 127:1836–1843.
- Simonneau G, Galié N, Rubin LJ: Clinical classification of pulmonary hypertension. J Am Coll Cardiol 2004, 43:S5–S12.
- Bonow R, Carabello B, Chatterjee K: ACC/AHA Guidelines for the Management of Patients with Valvular Heart Disease. J Am Coll Cardiol 2006, 48:e1–e143.
- 31. Vahanian A, Alfieri O, Andreotti F, Antunes MJ, Barón-Esquivias G, Baumgartner H, Borger MA, Carrel TP, De Bonis M, Evangelista A, Falk V, lung B, Lancellotti P, Pireard P, Price S, Schafers HJ, Schuler G, Stepinska J, Swedberg K, Takkenberg J, Von Oppell UO, Windecker S, Zamorano JL, Zembala M, Bax JJ, Ceconi C, Dean V, Deaton C, Fagard R, Funck-Brentano C, *et al*: Guidelines on the management of valvular heart disease (versión 2012). *Eur Heart J* 2012, 33(19):2451-96.

- Cotrim C, Miranda R, Loureiro MJ, Almeida S, Lopes L, Almeida AR, Fernandes R, Simões O, Cordeiro A, Cordeiro P, Carrageta M: Echocardiography during treadmill exercise testing for evaluation of pulmonary artery systolic pressure: advantage of the method. *Rev Port Cardiol* 2008, 27(4):453–461.
- Almeida AR, Cotrim C, Miranda R, Almeida S, Lopes L, Loureiro MJ, Simões O, Cordeiro P, Fazendas P, João I, Carrageta M: Echocardiography during treadmill exercise testing in a patient with mitral stenosis. *Rev Port Cardiol* 2009, 28(2):195–199.
- 34. Agrícola E, Oppizzi M, Pisani M, Margonato A: Stress echocardiography in heart failure. *Cardiovascular Ultrasound* 2004, 2:11.
- Collins N, Bastian B, Quiqueree L, Jones C, Morgan R, Reeves G: Abnormal pulmonary vascular responses in patients registered with systemic autoimmunity database: Pulmonary Hypertension Assessment and screening Evaluation using stress echocardiography (PHASE-I). *Eur J Echocardiogr* 2006, 19:1–8.
- Picano E, Pibarot P, Lancellotti P, Monin JL, Bonow RE: The emerging role of exercise testing and stress echocardiography in valvular heart disease. J Am Coll Cardiol 2009 Dec 8, 54(24):2251–2260.
- Cotrim C, Loureiro MJ, Miranda R, Lohmann C, Simões O, Cordeiro P, Fernandes R, Almeida S, Lopes L, Carrageta M: Right ventricular dilatation during exercise. A new sign? *Rev Port Cardiol* 2007, 27(9):939–940.
- Cotrim C, Loureiro MJ, Miranda R, Almeida S, Almeida AR, Simões O, Cordeiro P, Carrageta M: Should right ventricular dilatation during exercise have clinical implications in patients with chronic thromboembolic pulmonary hipertension? Case report. Cardiovascular Ultrasound 2007, 5:50.
- Cotrim C, Simões O, Loureiro MJ, Cordeiro P, Lopes L, Almeida S, Ialá M, Miranda R, Carrageta M: Stress echocardiography in the evaluation of exercise physiology in patients with severe arterial pulmonary hypertension. New methodology. *Rev Port Cardiol* 2005, 24(12):1452–1460.
- Lopes LR, Loureiro MJ, Miranda R, Almeida S, Almeida AR, Cordeiro A, Cotrim C, Carrageta M: The usefulness of contrast during exercise echocardiography for the assessment of systolic pulmonary pressure. *Cardiovasc Ultrasound* 2008, 6:51.
- 41. Peteiro J, Monserratt L, Castro-Beiras A: Labil sub aortic obstruction, during exercise stress echocardiography. *Am J Cardiol* 1999, 84(9):1119–23,A10-1.
- 42. Lau TK, Navarijo J, Stainback RF: **Pseudo-False-Positive exercise treadmill testing.** *Tex Heart Inst J* 2001, **28**:308–341.
- Cotrim C, João I, Victor AR, Fazendas P, Cordeiro P, Sequeira A, Henriksson I, Oliveira LM, Carrageta M: Exercise induced ventricular gradient in a young patient with a positive treadmill test and normal coronary arteries. *Rev Port Cardiol* 2002, 21(3):331–335.
- Cotrim C, Loureiro MJ, Simões O, Cordeiro P, Henriksson I, Vinhas H, Almeida A, Carrageta M: Intraventricular gradient during effort in a professional soccer player. *Rev Port Cardiol* 2005, 24(11):1395–1401.
- Cotrim C, Almeida AG, Carrageta M: Clinical significance of intraventricular gradient during effort in an adolescent karate player. Cardiovasc Ultrasound 2007, 5:39.
- 46. Corrado D, Pelliccia A, Bjørnstad H, Vanhees L, Biffi A, Borjesson M, Panhuyzen-Goedkoop N, Deligiannis A, Solberg E, Dugmore D, Mellwig KP, Assanelli D, Delise P, Van-Buuren F, Anastasakis A, Heidbuchel H, Hoffmann E, Fagard R, Priori SG, Basso C, Arbustini E, Blomstrom-Lundqvist C, McKenna WJ, Thiene G: Study Group of Sport Cardiology of the Working Group of Cardiac Rehabilitation and Exercise Physiology and the Working Group of Cardiology: Cardiovascular pre-participation screening of young competitive athletes for prevention of sudden death: proposal for a common European protocol. Consensus statement of Study Group of Sport Cardiology of the Working Group of Cardiac Rehabilitation and Exercise Physiology and Working Group of Myocardial and Pericardial Diseases of European Society of Cardiology. Eur Heart J 2005, 26:516–24.
- Cotrim C, Almeida AR, Miranda R, Almeida AG, Cotrim H, Picano E, Carrageta M: Stress-induced intra-ventricular gradients in symptomatic athletes during upright exercise continuous wave Doppler echocardiography. *Am J Cardiol* 2010, **106**(12):1808–1812.
- 48. Yotti R: Qué significado tiene un gradiente de presión intraventricular sistólico durante el ejercicio? *Rev Esp Cardiol* 2004, **57**:1139–1142.
- Grose R, Maskin C, Spindola-Franco H, Yipintsoi T: Production of left ventricular cavitary obliteration in normal man. *Circulation* 1981, 64:448–455.
- 50. Firoozi S, Sharma S, McKenna W: Risk of competitive sport in young athletes with heart disease. *Heart* 2003, 89:710–714.

- 51. Paz M, Aguilera B: Causes of Sudden Death During Sports Activities in Spain. *Rev Esp Cardiol* 2002, 55:347–358.
- Maron B, Zipes D: 36<sup>th</sup> Bethesda Conference. Introduction: Eligibility recomendations for competitive athletes with cardiovascular abnormalities – general considerations. J Am Coll Cardiol 2005, 45:1318–1321.
- Bueno F, Isabel R, Salguero R, Doblas J, Pinilla J, Galván E: Effect of exercise on systolic left ventricular outflow velocity in healthy adults. *Rev Esp Cardiol* 2006, 59:180–182.
- Cotrim C, Almeida AG, Carrageta M: Do healthy individuals develop intraventricular gradients during exertion? *Rev Port Cardiol* 2008, 27(11):1367–1375.
- Lopes A, Cotrim C, Martins JD, Pinto F: Exercise-induced intraventricular obstruction in a child with near syncope and chest pain during exercise. *Pediatric Cardiol* 2011, 32(7):1032–1035.
- Picano E, Henein M: Stress echocardiography in children. In Stress echocardiography. 5th edition. Edited by Picano E. Berlin Heidelberg: Springer; 2009:523–35.
- Bueno FC, Bailón IR, Salguero RL, Doblas JJG, Cabeza AP, Hernández JP, Franco AD, Hidalgo LM, Galván ET: Obstrucción dinámica intraventricuar izquierda inducida por esfuerzo. *Rev Esp Cardiol* 2004, 57(12):1179–1187.
- Bueno FC, Doblas JJ, Garcia AM, Pinilla JMG, Navarro MJ, Galván ET: Effort angina, normal coronary angiogram and dynamic left ventricular obstruction. J Am Soc Echocardiogr 2007, 20:415.
- Miranda R, Cotrim C, Cardim N, Almeida S, Lopes L, Loureiro MJ, Simões O, Cordeiro P, Fazendas P, João I, Carrageta M: Evaluation of left ventricular outflow tract gradient during treadmill exercise and in recovery period in orthostatic position, in patients with hypertrophic cardiomyopathy. *Cardiovasc Ultrasound* 2008, 6:19.
- 60. Picano E: Stress echocardiography. From a pathophysiological toy to a diagnostic tool. *Circulation* 1992, **85**:1604–1612.
- Cotrim C, Loureiro MJ, Miranda R, Almeida AG, Cotrim H, Andrade JP, Picano E, Carrageta M: Efficacy of beta-blocker therapy in symptomatic athletes with exercise-induced intra-ventricular gradients. *Cardiovasc Ultrasound* 2010, 8:38.
- 62. Cabrera-Bueno F, Pinilla JMG, Doblas JJG, *et al*: **Beta-blocker therapy for dynamic left ventricular outflow tract obstruction induced by exercise.** *Int J Cardiol* 2007, **117**(2):222–6.
- Scandura S, Arcidiacono S, Felis S, Barbagallo G, Deste W, Drago A, Calvi V, Giuffrida G: Dynamic obstruction to left ventricular outflow during dobutamine stress echocardiography: the probable mechanisms and clinical implications. *Cardiologia* 1998, 43:1201–1208.
- Pellikka PA, Oh JK, Bailey KR, Nichols BA, Monahan KH, Tajik AJ: Dynamic intraventricular obstruction during dobutamine stress echocardiography: a new observation. *Circulation* 1992, 86:1429–1432.
- Cotrim C, Osório P, João I, Victor AR, Cordeiro P, Fazendas P, de Oliveira LM, Carrageta M: Do patients with intraventricular gradients during dobutamine stress echocardiography have intraventricular gradients during exercise testing? *Rev Port Cardiol* 2002, 21(12):1461–1465.
- Cotrim C, Almeida AG, Carrageta M: Exercise-induced intra-ventricular gradients as a frequent potential cause of myocardial ischemia in cardiac syndrome X patients. *Cardiovasc Ultrasound* 2008, 6:3.
- Elliott PM, Gimeno JR, Tomé MT, Shah J, Ward D, Thaman R, Mogensen J, McKenna WJ: Left ventricular outflow tract obstruction and sudden death risk in patients with hypertrophic cardiomyopathy. *Eur Heart J* 2006, 27(16):1933–1941.
- Maron M, Olivotto I, Zenovich A, Link M, Pandian N, Kuvin J, Nistri N, Cecchi F, Udelson J, Maron BJ: Hypertrophic Cardiomyopathy Is Predominantly a Disease of Left Ventricular Outflow Tract Obstruction. *Circulation* 2006, 114:2232–2239.
- Shah JS, Tome Esteban MT, Thaman R, Sharma R, Mist B, Pantazis A, Ward D, Kohli SK, Page SP, Demetrescu C, Sevdalis E, Keren A, Pellerin D, McKenna WJ, Elliott PM: Prevalence of Exercise Induced Left Ventricular Outflow Tract Obstruction in Symptomatic Patients with Non-obstructive Hypertrophic Cardiomyopathy. *Heart* 2008, 94:1288–1294.
- Cotrim C, Loureiro MJ, Simoes O, Miranda R, Cordeiro P, Ialá M, Matias C, João I, Carrageta M: Evaluation of hypertrophic obstructive cardiomyopathy by exercise stress echocardiography. New methodology. *Rev Port Cardiol* 2005, 24(11):1319–1327.
- Maron BJ, Bonow RO, Cannon RO 3rd, Leon MB, Epstein SE: Hypertrophic Cardiomyopathy: Interrelation of clinical manifestation, pathophysiology, and therapy. N Engl J Med 1987, 316(13):780–789.

- Kizilbash AM, Heinle SK, Grayburn PA: Spontaneous variability of left ventricular outflow tract gradient in hypertrophic obstructive cardiomyopathy. *Circulation* 1998, 97(5):461–466.
- Schwammenthal E, Schwartzkopff B, Block M, Johns J, Lösse B, Engberding R, Borggrefe M, Breithardt G: Döppler echocardiographic assessment of the pressure gradient during bicycle ergometry in hypertrophic cardiomyopathy. Am J Cardiol 1992, 69(19):1623–1628.
- Dimitrow P, Bober M, Michalowska J, Sorysz D, Dubiel J: Left ventricular outflow tract gradient provoked by upright position or exercise in hypertrophic cardiomyopathy without obstruction at rest. Letter Heart 2008, 94. Feb 15.
- Nistri S, Olivotto I, Maron MS, Grifoni C, Baldini K, Baldi M, Sgalambro A, Cecchi F, Maron BJ: Timing and significance of exercise-induced left ventricular outflow tract pressure gradients in hypertrophic cardiomyopathy. Am J Cardiol 2010 Nov 1, 106(9):1301–1306.
- de La Morena G, Caro C, Saura D, Marín F, Gimeno JR, González J, Oliva MJ, García-Navarro M, López-Cuenca A, Espinosa MD, Valdés M: Exercise Eco-Doppler in Hypertrophic Cardiomyopathy Patients. Determinant Factors of Exercise Intolerance. *Rev Esp Cardiol* 2013, 66:98–103.
- Cotrim CA, Adame PR, Pereira HH: Exercise echocardiography im hypertrophic cardiomyopathy – upright evaluation needed. Am J Cardiol 2011 Apr 1, 107(7):1101–1102.
- Dimitrow PP, Cotrim C, Cheng TO: Importance of upright posture during exercise in detection of provocable left ventricular outflow tract gradient in hypertrophic cardiomyopathy. *Am J Cardiol* 2011, 108(4):614.
- 79. Dimitrow PP, Cotrim C: Exercise echocardiography in hypertrophic cardiomyopathy. *Eur J Echocardiograph*. 2010 Oct 11, **9**:730.
- Cotrim C, Dimitrow PP, Cheng TO: Exercise Echocardiography in Hypertrophic Cardiomyopathy: Is Upright Evaluation Needed After All? *Rev Esp Cardiol* 2013. 66(6):513-514
- Willians L, Gruner C, Rakowski H: Left Ventricular Outflow Tract Obstruction in Hypertrophic Cardiomyopathy: Do We Need to Stand to Be Counted. J Am Soc Echocardiogr 2011, 24(1):3.
- Cotrim C, Almeida AR, Lopes L, Fazendas P, João I, Pereira H: What is really a nonobstructive hypertrohic cardiomyopathy? The importance of orthostatic position in exercise stress echocardiography. *ISRN Cardiol.* 2011, 2011:346797.
- Dimitrow PP, Cheng TO: Standing position alone or in combination with exercise as a stress test to provoke left ventricular outflow tract gradient in hypertrophic cardiomyopathy and other conditions. *Int J Cardiol* 2010, 143:219–222.
- Peteiro J, Bouzas-Mosquera A: Peak treadmill exercise echocardiography: not feasible? Eur Heart J 2009, 30(6):740.
- 85. Sicari R: Peak treadmill exercise echocardiography: not feasible? *Answer. Eur Heart J* 2009, **30**(6):740–741.
- 86. Hansen JE: Exercise instruments, schemes and protocols for evaluating the dyspneic patient. *Am Rev Respir Dis* 1984, **129**(Suppl):S25–S27.
- Lancellotti P, Lebois F, Simon M, Tombeux C, Chauvel C, Pierard LA: Prognostic importance of quantitative exercise Doppler echocardiography in asymptomatic valvular aortic stenosis. *Circulation* 2005, 112(Suppl I):1377–382.
- Marechaux S, Hachicha Z, Bellouin A, Dumesnil JG, Meimoun P, Pasquet A, Bergeron S, Arsenault M, Tourneau T, Ennezat PV, Pibarot P: Usefulness of exercise-stress echocardiography for risk stratification of true asymptomatic patients with aortic valve stenosis. *Eur Heart J* 2010, 31:1390–1397.
- Leurent G, Donal E, Place C, Chabanne C, Gervais R, Fougerou C, Helloco A, Daubert JC, Mabo P, Laurent M: Argument for a Doppler echocardiography during exercise in assessing asymptomatic patients with severe aortic stenosis. *Eur J Echocardiograph*. 2009, 10:69–73.
- Das P, Rimington H, Chambers J: Exercise testing to stratify risk in aortic stenosis. Eur Heart J 2005, 26:1309–1313.
- Piçarra BC, Miranda R, Cotrim C, Almeida AR, Lopes L, João I, Pereira H: Dyspnea in aortic stenosis: appearences can be deceptive. *Rev Port Cardiol* 2012, 31(1):27–30.

#### doi:10.1186/1476-7120-11-26

**Cite this article as:** Cotrim *et al.*: **Clinical applications of exercise stress echocardiography in the treadmill with upright evaluation during and after exercise.** *Cardiovascular Ultrasound* 2013 11:26.

### Submit your next manuscript to BioMed Central and take full advantage of:

- Convenient online submission
- Thorough peer review
- No space constraints or color figure charges
- Immediate publication on acceptance
- Inclusion in PubMed, CAS, Scopus and Google Scholar
- Research which is freely available for redistribution

) BioMed Central