# REVIEW

# **Open Access**

# Myocardial tissue characterisation using echocardiographic deformation imaging



Mohammed A. Moharram<sup>1</sup>, Regis R. Lamberts<sup>2</sup>, Gillian Whalley<sup>1</sup>, Michael J. A. Williams<sup>1</sup> and Sean Coffey<sup>1\*</sup>

# Abstract

Myocardial pathology results in significant morbidity and mortality, whether due to primary cardiomyopathic processes or secondary to other conditions such as ischemic heart disease. Cardiac imaging techniques characterise the underlying tissue directly, by assessing a signal from the tissue itself, or indirectly, by inferring tissue characteristics from global or regional function. Cardiac magnetic resonance imaging is currently the most investigated imaging modality for tissue characterisation, but, due to its accessibility, advanced echocardiography represents an attractive alternative. Speckle tracking echocardiography (STE) is a reproducible technique used to assess myocardial deformation at both segmental and global levels. Since distinct myocardial pathologies affect deformation differently, information about the underlying tissue can be inferred by STE. In this review, the current available studies correlating STE deformation parameters with underlying tissue characteristics in humans are examined, with separate emphasis on global and segmental analysis. The current knowledge is placed in the context of integrated backscatter and the future of echocardiographic based tissue characterisation is discussed. The use of these imaging techniques to more precisely phenotype myocardial pathology more precisely will allow the design of translational cardiac research studies and, potentially, tailored management strategies.

Keywords: Echocardiography, Strain, Speckle tracking, Fibrosis, Myocardial histology

# Introduction

The primary aim of non-invasive cardiac imaging is to provide information on the diagnosis and severity of underlying cardiac conditions. Many myocardial pathologies are distributed non-homogeneously and thus diagnosis may be unreliable using global assessments (such as ejection fraction or global longitudinal strain). More advanced characterisation of the underlying tissue, such as with cardiac magnetic resonance (CMR) imaging may allow more accurate diagnosis (Fig. 1). With notable exceptions (such as bone scintigraphy in amyloidosis [1]), cardiac magnetic resonance (CMR) imaging currently occupies this niche in cardiac imaging, with tissue characterisation performed using late gadolinium enhancement imaging and methods such as parametric and nonparametric T1, T2 and T2\* imaging [2]. However, echocardiography remains the most common cardiac imaging procedure performed in clinical practice, due to its

B٨

<sup>1</sup>Department of Medicine – HeartOtago, Dunedin School of Medicine, University of Otago, Box 56, Dunedin, PO 9054, New Zealand Full list of author information is available at the end of the article

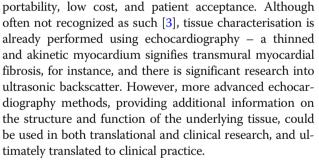

One such method is speckle tracking-echocardiography (STE). The tracking of grayscale speckles is independent from insonation angle and partially independent from translational movement of the heart, allowing myocardial deformation analysis without being restrained by the limitations of earlier technologies that were dependent on tissue velocity [4]. The most commonly used measurements are those of strain (the change in length compared to initial length), strain rate (SR, strain divided by time), and rotation (or twist). Strain measures can be reported for localized areas of interest (segmentally, Fig. 2), or measured over the whole chamber assessed (global). A recent

© The Author(s). 2019 **Open Access** This article is distributed under the terms of the Creative Commons Attribution 4.0 International License (http://creativecommons.org/licenses/by/4.0/), which permits unrestricted use, distribution, and reproduction in any medium, provided you give appropriate credit to the original author(s) and the source, provide a link to the Creative Commons license, and indicate if changes were made. The Creative Commons Public Domain Dedication waiver (http://creativecommons.org/publicdomain/zero/1.0/) applies to the data made available in this article, unless otherwise stated.

<sup>\*</sup> Correspondence: sean.coffey@otago.ac.nz

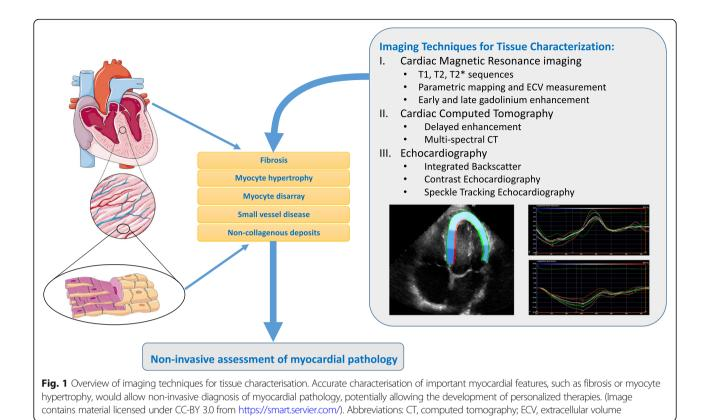

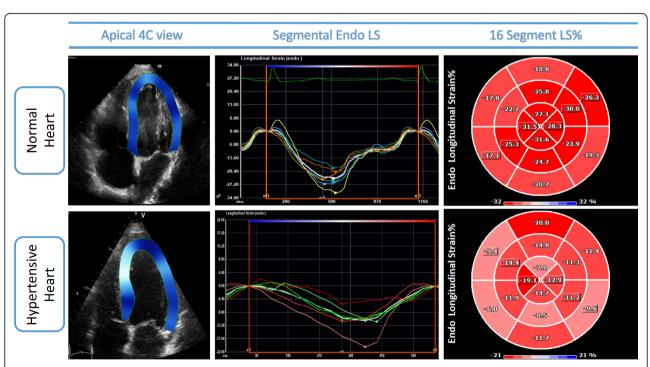

**Fig. 2** Segmental Speckle Tracking longitudinal strain analysis. Segmental analysis of longitudinal strain in a normal heart (top row) compared to a patient with advanced hypertensive heart disease with reduced longitudinal strain (lower row). The longitudinal strain curves show deformation of individual segments which is reflected in the 16-segment Bull's eye. In this case, segmental strain is relatively globally impaired due to the homogeneous myocardial distribution of the condition. Abbreviations: Apical 4C, apical four chamber view; Endo, endocardial, LS, longitudinal strain

excellent review covers deformation measures in more detail [4].

Deformation of a particular myocardial segment is dependent on cardiomyocyte function, myofibre architecture, tissue elasticity and fibrosis, as well as being affected by intracavity pressure and the function of neighboring segments [5]. In this narrative review, we examine the utility of STE deformation imaging for tissue characterisation, focusing on studies comparing imaging with the gold standard of ex-vivo tissue analysis, rather than on comparison with other imaging modalities.

# STE deformation for tissue characterisation

While other modalities such as CMR assess tissue characteristics through changes in the acquired myocardial tissue images [6], STE deformation parameters assess the impact of underlying pathology on tissue function [7]. Histological and pathophysiological changes affecting the extracellular matrix, cardiomyocyte contractile and/or regulatory proteins influence myocardial mechanics. Previously, the role of the extracellular matrix (ECM) in myocardial contraction and stiffness has been highlighted [8, 9], and changes in the ECM increase myocardial stiffness even after preventing myocyte hypertrophy in preclinical models [10]. On the cellular level, the changes affecting contractile and regulatory proteins have been shown to impact cardiomyocyte mechanics [11, 12]. These changes in cardiomyocyte mechanics are reflected in the deformation parameters assessed by STE, which can detect and quantify the amount as well as the rate of deformation of myocardial segments and is linked to a particular pattern of change in the myocardial tissue [13–15]. The concept of myocardial strain was initially introduced to help understand elastic stiffness of myocardial tissue [7]; strain rate represents the shortening velocity of myocardial fibre, which can be expressed as a force-velocity-length relation [16]. Strain and SR can be used as a contractility measure; however, STE can detect a specific pattern of change comprising various deformation parameters, which can be used to characterise underlying tissue histopathological changes.

#### Global STE deformation for tissue characterisation

STE deformation can be assessed on both global and segmental levels [17]. Global deformation measures have been compared to histological examination in a limited number of studies (Table 1) and are based on the assumption that the pathological process affects the myocardium of the assessed chamber in a global and even manner. This is not true for patients with hypertrophic cardiomyopathy (HCM), and it is therefore no surprise that global LV deformation parameters showed no significant change in studies (in patients with preserved LV ejection fraction (EF)) investigating the incidence of ventricular arrhythmias [18], myocardial fibrosis [13, 19] and histopathological changes pertinent to HCM [13]. However, in the same studies, septal deformation parameters showed significant correlations with the corresponding pathologies [13, 18, 19].

Conversely, pathologies globally affecting the myocardium have been shown to be significantly correlated with deformation parameters. Myocardial fibrosis in patients with advanced heart failure have been linked to the degree of change in LV global longitudinal strain (GLS) [20]. Similarly, correlations have been reported between myocardial fibrosis and GLS in patients with severe aortic stenosis (AS) [21-23]. In patients with myocarditis, GLS and SR parameters of the LV have been shown to be correlated with the degree of cellular infiltrate during the acute phase [24, 25]. However, while global myocardial deformation has proven utility in diagnosis and prognosis [4, 26, 27], segmental deformation may provide tissue characterisation on a more regional level, allowing diagnosis of pathologies with a nonuniform distribution.

There has been only limited investigation into the relationship between deformation and other myocardial pathologies at the tissue level. In cardiac amyloidosis, GLS magnitude is inversely correlated with severity of amyloid deposition on endomyocardial biopsy [28]. Although we could not find direct comparisons with myocardial histology, in Friedreich's ataxia cardiomyopathy, GLS (but not longitudinal strain rate) was associated with more advanced disease on imaging criteria [29]. To the best of our knowledge, a direct link between the underlying histology and echocardiographic deformation measures has yet to be established in Fabry disease, but impairment of GLS correlates with degree of late gadolinium enhancement on cardiac MRI [30].

## Segmental STE deformation for tissue characterisation

The following sections discussing segmental STE deformation in hypertrophic cardiomyopathy, aortic stenosis, and dilated cardiomyopathy are summarised in Table 2.

## Hypertrophic cardiomyopathy - histological findings

HCM is characterised by histopathological changes including hypertrophy of cardiomyocytes, interstitial fibrosis, myocyte disarray, and small vessel disease (small intramural coronary arteriole dysplasia (SICAD)) [31], with examples shown in Fig. 3. Kobayashi et al. [13] investigated the correlation between STE deformation indices and underlying histopathology in 171 patients with HCM undergoing

Study	Patients and Pathology	Assessed global measures	Assessed Segmental measures	Tissue correlates	Correlations between global measures and tissue correlates	Correlations between segmental measures and tissue correlates
Almaas et al. 2013 (18).	63 patients. 24 patients had septal myectomy samples analysed. HCM with/ without ventricular arrhythmia.	GLS (n = 63); HCM without ventricular arrhythmias (mean(SD)) -14.7 (3.4), with ventricular arrhythmias -12.2 (3.7).	SSL ( $n = 63$ ); HCM without ventricular arrhythmia (mean(SD)) -13.6 (5.6), with ventricular arrhythmia - 9.0 (4.0).	Fibrosis (perivascular, interstitial, subendocardial, replacement).	-	SSL ( $n = 24$ ); total fibrosis ( $\mathbb{R}^2$ 0.31, P < 0.05), interstitial fibrosis ( $\mathbb{R}^2$ 0.36, P < 0.05), replacement fibrosis ( $\mathbb{R}^2$ 0.03, NS).
Almaas et al. 2014 (19).	HCM (n = 32).	(Total fibrosis> = 15%) GLS (OR 1.27, NS), GCS (OR 1.08, NS).	(Total fibrosis> = 15%) Septal LS (OR 1.38, $P < 0.05$ ), (Multivariate OR 1.79, P < 0.05). Septal CS (OR 1.06, NS).	Fibrosis (Total, interstitial, replacement).	-	SSL with fibrosis: total ( $r = 0.50$ , $P < 0.05$ ), interstitial ( $r = 0.40$ $P < 0.05$ ), replacement fibrosis ( $r = 0.28$ , NS).
Kobayashi et al. 2013 (13).	HCM ( <i>n</i> = 171).	3 subgroups: HCM without hypertension, HCM with hypertensive heart disease without HCM. GLSR (mean(SD)) (-1.05 (0.3), - 1.01 (0.3), and - 1.14 (0.3), NS respectively) and SRe (1.03 (0.4), 0.96 (0.4), and 1.09 (0.3), NS, respectively).	3 subgroups: HCM without hypertension, HCM with hypertension, and hypertensive heart disease without HCM. Basal SSRs (mean(SD)) (– 0.87 (0.5), – 0.95 (0.5), and – 0.98 (0.4), NS, respectively) and SSRe (0.76 (0.5), 0.86 (0.5), and 0.82 (0.5), NS, respectively).	Myocyte hypertrophy, myocyte disarray, SICAD, interstitial fibrosis.	_	SSRe, myocyte disarray $-0.19$ , $P < 0.05$ . SSRs, myocyte hypertrophy 0.21, P < 0.05, myocyte disarray 0.23 $P < 0.05$ .
Witjas- Paalberends, et al. 2014 (11).	HCM (n = 46).	GLS (mean(SD)) was reduced in both HCM <sub>MUT</sub> (– 16.0 (3.2)%) and HCM <sub>SMN</sub> (– 15.1 (3.1)%) compared with controls (– 21.0 ( 3.2)%, $P < 0.001$ and $P <$ 0.05 respectively).	SSL (mean(SD)) (%) HCM <sub>MUT</sub> (-7.0 (4.3) <i>P</i> < 0.001, SSRs(1/s) -0.64 (0.58), <i>P</i> < 0.05, SSRe (1/s) 0.47 (0.33) <i>P</i> < 0.001 versus controls).	Cardiomyocyte maximal developed tension.	-	Basal SSL: maximal tension (Spearman's ρ 0.46, <i>P</i> < 0.05).
Park et al. 2019 (23).	Severe AS ( <i>n</i> = 71)	GLS (mean(SD)) (fibrosis, mild – 16.30 (2.97), moderate – 14.76 (3.95), severe –12.65 (3.07), P < 0.05)	-	Fibrosis.	GLS, r = 0.421, $P < 0.001$ . Multivariate regression ( $R^2$ 0.35, P < 0.05).	-
Ávila- Vanzzini et al. 2016 (21).	Severe AS (n = 18).	Patients with more than 50% of PIELV and PIEF had (GLS (mean(SD)): $-11.7$ (3.3)% vs. $-17.1$ (1.7)%, $P < 0.05$ ). Patients with more than 50% fibrosis had significantly lower GLS.	-	Myocardial interstitial fibrosis, Fatty infiltration.	GLS: Fibrosis (R <sup>2</sup> 0.661, <i>P</i> < 0.05).	-
Fabiani et al. 2016 (22).	Severe AS ( $n = 36$ , Histological analysis; $n = 23$ ).	GLS % (n = 36) (mean(SD)) -14.0 (3.88).	SSRs (1/s) (mean(SD)) -0.58 (0.17), SSRe (1/s) 0.62 (0.32), SSL (%) – 9.63 (2.97).	Fibrosis, interstitial miRNA-21, plas- matic miRNA- 21.	GLS, fibrosis: $R^2 = 0.30$ and $P < 0.05$ . Interstitial miRNA-21, GLS: $R^2 = 0.34$ and P < 0.05.	SSL, Fibrosis: $R^2 =$ 0.36 and $P < 0.05$ ; SSRs: $R^2 = 0.39$ and P < 0.001; SSRe: $R^2 = 0.35$ and $P <$ 0.05. Interstitial miRNA- 21, SSL: $R^2 = 0.32$ and $P < 0.05$ Plasmatic miRNA- 21, SSL: $R^2 = 0.35$ ;

# Table 1 Summary of studies correlating global deformation parameters with tissue characteristics

21, SSL: R<sup>2</sup> = 0.35; P < 0.05.

Study	Patients and Pathology	Assessed global measures	Assessed Segmental measures	Tissue correlates	Correlations between global measures and tissue correlates	Correlations between segmental measures and tissue correlates
Cameli et al. 2016 (20).	DCM, ICM (n = 47).	Patients with extensive fibrosis (> 50%) versus fibrosis( $\leq$ 50%); GLS, GCS and torsion (mean(SD)) (- 5.4 (2.2) vs - 15.2 (9.1)%, P < .0001; - 10.9 (3.1) vs - 16.2 (9.8)%, P < 0.05 and 4.2 (1.3) vs 6.6 (2.5)°, respectively).	_	Myocardial fibrosis.	GLS (r = 0.75, P < 0.001). GCS and LV torsion (r = 0.61, P < 0.05 and r = 0.52, P < 0.05, respectively).	-
Escher et al. 2013 (24).	Myocarditis (n = 25).	In the acute phase all patients showed a reduction in GLSR (mean(SD)) (0.53 (0.29) 1/s) and GLS ( $-$ 8.36 (3.47)%) At follow-up GLS and GLSR were significantly lower in patients with inflammation, in contrast to the patients without inflammation ( $-$ 9.4 (1.4) versus $-$ 16.8 (2.0)%, $P < 0.0001$ ; 0.78 (0.4) versus 1.3 (0.3) 1/s, respectively).	-	Lymphocytic infiltrates, monocytes/ macrophages (Mac-1).	GLS; lymphocytic infiltrates (for CD3 $r$ = 0.7, $P$ < 0.0001, and LFA-1 $r$ = 0.8, $P$ < 0.0001) but not with monocytes/macro- phages (Mac-1).	
Kasner et al. 2013 (25).	Acute myocarditis (n = 34).	GLS (mean(SD)) (No myocarditis vs acute myocarditis – 17.86 (3.86) vs – 10.24 (4.12), P < 0.05) GLSR (No myocarditis vs acute myocarditis 1.24 (0.26) vs 0.79 (0.27), $P <$ 0.05).	-	_	-	-
Mehta et al. 2019 [28].	Cardiac Amyloidosis (n = 59)	GLS (mean (SD)) in patients with low-to- moderate amyloid bur- den versus patients with high amyloid burden – 10.7 (4.9) vs – 6.4 (3.7), P < 0.05.	-	-	-	-

HCM Hypertrophic cardiomyopathy, GLS global longitudinal strain, SSL septal longitudinal strain, GCS global circumferential strain, NS not significant, AS aortic stenosis, PIELV percentage of infiltrating intra-endocardial lipid vacuoles, PIEF percentage of intra-endomyocardial fibrosis, GLSR global longitudinal systolic strain rate, SRe early systolic strain rate, SSRe septal systolic strain rate, SSRe septal early diastolic strain rate, SICAD small intramural coronary arteriole dysplasia, HCM<sub>MUT</sub> sarcomere mutation-positive HCM, HCM<sub>SMN</sub> sarcomere mutation-negative HCM, Mac-1 Macrophage 1 antigen, LFA-1 Lymphocyte function-associated antigen 1, MRI magnetic resonance imaging, FA-CM Friedreich ataxia cardiomyopathy

septal myectomy compared with patients with hypertensive heart disease. Comparing the histology of the resected basal septum with SR in the corresponding segment, they found decreasing magnitude of systolic and early diastolic longitudinal SR with increasing myocyte hypertrophy, interstitial fibrosis, SICAD, and fibre disarray. After adjustment for clinical and other echocardiographic variables, a linear relationship between longitudinal systolic SR was seen with myocyte hypertrophy and disarray, but not with SICAD or fibrosis, while early diastolic SR was independently associated with all four conditions.

### Hypertrophic cardiomyopathy - functional findings

The same group correlated STE deformation parameters with in vitro mechanics of isolated trabecular muscle in 122 HCM patients [12], and showed that resting tension (the tension measured when the muscle was mounted on the measurement instrument) and developed tension (the maximum tension developed after lengthening the muscle) were significantly correlated with longitudinal systolic strain and early diastolic SR. In multivariate analysis (which included degree of myocyte disarray and interstitial fibrosis), both systolic strain and early diastolic SR were independently associated with both

Pathological		Segmental STE Parameter		
Condition		SRS	SRE	
Hypertrophic Cardiomyopathy	/			
	Myocyte hypertrophy	↓ <sup>a</sup>	$\downarrow$	
	Myocyte disarray	$\downarrow$	$\downarrow$	
	Small intramural coronary arteriole dysplasia	$\downarrow$	$\downarrow$	
	Interstitial fibrosis	$\downarrow$	$\downarrow$	
Dilated Cardiomyopathy				
	Myocyte diameter	$\downarrow$	$\downarrow\downarrow$	
	Interstitial fibrosis	NS	NS	
Gene expression	Transforming growth factor ß-1	NS	NS	
	Collagen type I, Collagen type III	NS	$\downarrow$	
	Titin isoform N2B	NA	$\downarrow$	
	Titin isoforms N2BA	NA	↓b	
	SERCA2a	$\downarrow$	$\downarrow$	
	Phospholamban	NS	NS	
	Phosphorylated Smad2/3	NS	$\downarrow$	
Protein expression	SERCA2a	$\downarrow$	$\downarrow$	
	Phosphorylated PLB	$\downarrow$	$\downarrow$	
	Phosphorylated Smad2/3	NS	NS	
Aortic Stenosis				
	Interstitial fibrosis	$\downarrow$	$\downarrow$	
	Tissue miRNA-21 levels	NS	NS	

Table 2 Summary of findings in hypertrophic cardiomyopathy, dilated cardiomyopathy and aortic stenosis

a) Negative correlation between the absolute value of the deformation and the variable; the higher the value of the variable, the lower the deformation. b) Positive correlation between the absolute value of the deformation and the variable; the higher the value of the variable, the higher the deformation. Abbreviations: NA, not assessed or data not provided; NS, not statistically significant; SR<sub>5</sub>, systolic strain rate; SR<sub>E</sub>, early diastolic strain rate; STE, speckle tracking echocardiography; SERCA2a, Sarcoplasmic Reticulum Ca<sup>2+</sup>-ATPase

resting and developed cardiomyocyte tension. Similarly, in a separate study of 46 HCM patients, longitudinal strain in the basal septum was modestly correlated with maximal tension developed by single cardiomyocytes isolated from resected septal myocardium [11].

#### Aortic stenosis

STE strain was compared with histological analysis of basal septal myocardial biopsy obtained in 23 patients with AS undergoing aortic valve replacement surgery [22]. Histological assessment of fibrosis included quantitative measurement of fibrosis area and tissue microRNA miR-21 (which has a well-established association with interstitial fibrosis [32]). Myocardial fibrosis percentage area was significantly correlated with the deformation measures of longitudinal systolic strain and SR, and early diastolic SR, in the corresponding segment. Longitudinal systolic strain was also correlated with interstitial miR-21.

## Dilated cardiomyopathy

Samples from hearts explanted from patients with dilated cardiomyopathy (DCM) undergoing heart transplantation provide an invaluable opportunity to analyze STE associations, albeit in a select population. In a very elegant study by Cordero-Reyes et al., histological features, messenger RNA and protein expression, were compared with segmental STE deformation (longitudinal, circumferential and radial strain and SR measured at the LV apex, mid lateral wall, mid septum, and the right ventricular (RV) free wall) in 20 individuals with DCM [14]. A statistically significant association was found between myocyte diameter and longitudinal and circumferential strain and SR - segments with higher myocyte diameters had less deformation. However, in these patients with end-stage DCM, the range of values of fibrosis was minimal, and no association was seen between fibrosis percentage and segmental deformation. Expression of the calcium cycling proteins sarcoplasmic reticulum Ca<sup>2+</sup> ATPase (SERCA2a) and phospholamban was correlated with segmental deformation measures, but again, likely due to the limited range of values, no association was seen with fibrosis-related mRNA and measured protein expression (collagen type I and III, transforming growth factor ß1, and phosphorylated

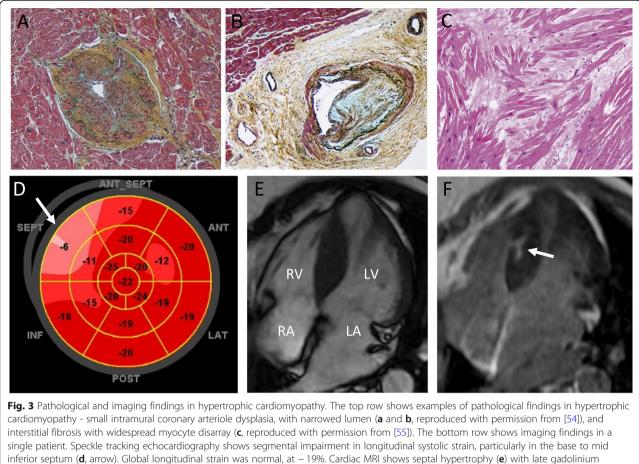

enhancement (**f**, arrow), corresponding to the area of impaired strain. Abbreviations: LA, left atrium; LV, left ventricle; RA, right atrium; RV, right ventricle

Smad2/3). The titin isoforms N2B and N2BA tend to relate, respectively, to increased and decreased myocardial stiffness, and the study confirmed this by finding a negative correlation between deformation measures and N2B, and a positive correlation with N2BA. In a separate group of 8 patients, repeated measures were made in patients having LV assist device implantation, and this showed a strong association between change in SER-CA2a and titin N2BA, and longitudinal and circumferential strain and SR (but not radial strain).

# Other cardiomyopathies

While segmental STE deformation imaging has an important role in the diagnosis of cardiac amyloidosis [33, 34], only one study assessed the degree of amyloid deposition in left ventricular tissue directly [34]. Segments in hearts from three cardiac transplantation patients was correlated with segmental STE LS; a total of 51 segments from three hearts were assessed, with the higher the degree of deposited amyloid in the cardiac tissue, the worse the segmental longitudinal strain. A single case

report comparing an explanted heart in a patient with cardiac sarcoidosis noted a relationship between areas of impaired systolic strain in both ventricles and macroand microscopic findings of granulomatous disease [35]. Although without histology correlation, in Fabry disease there is similarly a reduction in magnitude of segmental longitudinal strain in areas with disease involvement identified by cardiac MRI [30].

To summarize, the above-mentioned studies comparing STE deformation imaging with tissue analysis in patients with HCM, AS, DCM, and other cardiomyopathies suggest that a combination of LV echocardiographic imaging parameters can be used to better characterise underlying LV tissue architecture and function.

# **Right ventricle**

In the study by Cordero-Reyes et al. in patients with DCM [14], segmental STE deformation of the RV free wall had similar associations to those seen in the LV, namely increased myocyte diameter was associated with less deformation (longitudinal and circumferential strain

as well as systolic and early diastolic SR), and there was no association between deformation measures and interstitial fibrosis or fibrosis related proteins. Increased SER-CA2a was associated with more segmental deformation, and, again similar to the LV, there was a negative correlation between deformation measures and titin isoform N2B, and a positive correlation with titin isoform N2BA.

### Left atrium

The left atrium (LA) has three distinct roles in LV filling - in addition to atrial contraction, it acts as a reservoir and a conduit for pulmonary venous return [36]. Atrial cardiomyocytes differ from those in the ventricle in many physiological and functional aspects [36]. These differences, when added to the unique geometry and structure of both atria, make it necessary to study the deformation and mechanics of atria independently from ventricles. Despite having some limitations regarding methodology and reference values [17], STE deformation imaging provides valuable information about atrial mechanics and its correlation with a range of cardiac conditions [36]. A recent consensus document regarding STE deformation analysis was published to standardize the methodology applied for the assessment of these chambers [37]. The difficulty in accurately co-localizing imaging and tissue samples in the atria, as well as the frequent involvement of the entire atrium in a disease process, means that studies tended to focus on global LA deformation.

Her et al. investigated LA deformation in 50 patients with mitral valve disease undergoing mitral valve replacement or repair, 28 of whom had mitral stenosis (MS) [15]. All patients with MS had rheumatic valve disease compared to only four patients with mitral regurgitation (MR), and 75% of patients with MS had atrial fibrillation (AF) compared to 50% of those with MR. LA global strain was significantly correlated with the degree of LA fibrosis, independent of age, rhythm, or type of mitral valve disease. LA strain rate was also univariately associated with fibrosis, but this association was lost on multivariate analysis.

The association between LA STE strain and LA fibrosis was investigated in another study of 46 patients with MR due to mitral valve prolapse undergoing surgery, all of whom were in sinus rhythm [38]. Cameli et al. reported a strong negative correlation between LA global longitudinal systolic strain and LA fibrosis, which remained as an independent association after accounting for LA volume index, LA ejection fraction and LA area. There was a significant correlation between LA global longitudinal systolic strain and endocardial thickness. This was one of the few studies to report standard measures of diagnostic accuracy, and LA longitudinal strain had a higher area under the Receiver Operating Characteristic (ROC) curve than LA volume index or E/ e' ratio as a predictor of LA fibrosis percentage > 50% (area under the ROC curve 0.89).

No studies were found directly correlating segmental or global right atrial deformation with underlying tissue characteristics.

## Discussion

STE deformation imaging can be a powerful imaging modality to investigate many cardiac conditions. However, information on its use as a means to determine local pathological changes remains limited, which is likely related to the scarcity of human tissue samples. Despite this obstacle, the studies discussed in this review establish important links between STE deformation imaging and underlying histopathological changes, which will be valuable for the design of translational cardiac research studies.

Traditional echocardiographic global assessments such as LV volumes and LV EF are excellent for detecting global dilatation and dysfunction. Typically, once overt systolic dysfunction (as detected by impaired LV EF) is present, myocardial deformation analysis offers little additional diagnostic or prognostic information. There remain however many patients where differentiating primary cardiomyopathic processes from, for example, diabetes-related fibrosis or infiltrative processes at an earlier stage of their disease would be clinically important. In selected clinical cases, tissue characterisation is performed with CMR, but this technology is difficult to scale up for routine use. Echocardiography therefore will remain the primary imaging tool for most patients.

#### Backscatter and texture analysis

Prior to the advent of CMR, integrated backscatter, which measures the ultrasonic reflectivity of the region of interest, was a major focus of tissue characterisation research [39]. Studies in small series of patients show that backscatter is correlated with fibrosis in undifferentiated cardiomyopathy [40], DCM [41], and AS [42], and correlated with fibrosis, disarray and myocyte diameter in HCM (albeit correlated with RV endomyocardial biopsy findings) [43]. There was also a weak correlation found in a port-mortem study between atrial backscatter measurements and atrial interstitial area [44]. However, backscatter has limited ability to reflect fibrosis in those with lower levels of myocardial fibrosis, such as coronary artery disease [45]. Although there are modest relationships between backscatter and STE deformation measures [46], backscatter has major limitations compared to STE: the need for an intrinsic reference frame, the actual position of the sample volume, the limited validated views, the effect of image setting and the presence of artifacts and other reflectors [17]. However, recent advances in computing power and machine learning may improve reproducibility of intensity-based data [47, 48]. It is likely we will see automated assessment that overcomes some of the challenges associated with current methods.

# Limitations of speckle tracking-echocardiography

STE has a number of well-established limitations: it relies upon good image quality to allow accurate tracking and movement of a region of interest in and out of the image plane will affect strain measurement. This can be overcome using 3D imaging, which has its own limitations. In particular, there can be difficulty optimizing image quality over the whole 3D volume rather than a limited 2D slice, and frame rates are typically lower with 3D imaging. Less experienced sonographers also show lower levels of reproducibility of STE derived strain measures [49]. There also remains intervendor differences in STE derived measures, and this is particularly true of the segmental measures required for regional tissue characterisation [50, 51]. However, initiatives to standardize STE measurement across vendors are likely to provide improved reproducibility [17, 50, 51]. Finally, STE deformation only provides indirect assessment of tissue features as it relies on a change in tissue function. While this has the potential to be specific for certain conditions [52], in general, it will only allow detection of tissue abnormalities without specification of the cause of these- for example, impaired strain is unlikely to be able to distinguish amyloid infiltration from fibrosis on a segmental level.

## Conclusions

Beyond global assessment of myocardial and atrial function, segmental STE deformation measures have limited, but definite, evidence of providing information on the underlying tissue. These measures should be considered for use as surrogate outcomes in early stage clinical trials, with the aim of translating basic research findings to a stage where they can be tested in clinical outcomebased trials.

To move echocardiographic tissue characterisation into clinical utility, we believe the following four steps must be made. First, given the relatively small body of literature available, further research with larger numbers of participants and more in-depth tissue assessment (rather than just a focus on fibrosis alone) is required to provide the robust evidence base needed to rely on these surrogate measures. In particular, there is a distinct lack of studies focusing on the atria, which is especially important in the current context of increasing numbers of patients with atrial fibrillation. Second, formal measures of diagnostic accuracy should be reported, rather than simple correlations. Third, a method of integrating information including global function (such as the complementary information provided by LV shape, volume, EF and GLS) and segmental measures should be developed to allow more advanced phenotyping [53]. As Captur et al. have pointed out [2], based on preclinical studies there should be thousands of cardiomyopathies rather the limited number we diagnose now. Finally, it is possible that STE deformation will fail to provide the level of detail required. Now may be the time to redirect research efforts toward new methods of echocardiographic tissue characterisation, filling the void left after the decline of backscatter research.

#### Abbreviations

AF: Atrial Fibrillation; AS: Aortic Stenosis; CMR: Cardiac Magnetic Resonance Imaging; DCM: Dilated Cardiomyopathy; GLS: Global Longitudinal Strain; HCM: Hypertrophic Cardiomyopathy; LA: Left Atrium; LV: Left Ventricle; miRNA: MicroRNA; MR: Mitral Regurgitation; mRNA: Messenger Ribonucleic Acid; MS: Mitral Stenosis; PLB: Phospholamban; RA: Right Atrium; ROC: Receiver Operating Characteristic; RV: Right Ventricle; SERCA2a: Sarcoplasmic Reticulum Ca2 + –ATPase; SICAD: Small Intramural Coronary Arteriole Dysplasia; SR: Strain Rate; STE: Speckle Tracking Echocardiography; TGFB1: Transforming Growth Factor beta 1

#### Acknowledgements

Editorial assistance was received from Rosemary Stamm, Department of Medicine, University of Otago, New Zealand.

#### Authors' contributions

MAM and SC conceived and designed the review. MAM performed the literature search and wrote the first draft. RRL, GW, MJAW, and SC all provided critical revision of the article, and gave final approval for the article.

#### Funding

MAM was supported by the Tony Hocken Scholarship from the Department of Medicine, University of Otago, New Zealand.

#### Availability of data and materials

Not applicable.

**Ethics approval and consent to participate** Not applicable.

Consent for publication

## Not applicable.

**Competing interests** 

The authors declare that they have no competing interests.

#### Author details

<sup>1</sup>Department of Medicine – HeartOtago, Dunedin School of Medicine, University of Otago, Box 56, Dunedin, PO 9054, New Zealand. <sup>2</sup>Department of Physiology – HeartOtago, School of Biomedical Sciences, University of Otago, Dunedin, New Zealand.

#### Received: 10 April 2019 Accepted: 6 November 2019 Published online: 15 November 2019

#### References

- Gillmore JD, Maurer MS, Falk RH, Merlini G, Damy T, Dispenzieri A, Wechalekar AD, Berk JL, Quarta CC, Grogan M, et al. Nonbiopsy diagnosis of cardiac Transthyretin amyloidosis. Circulation. 2016;133(24):2404–12.
- Captur G, Manisty C, Moon JC. Cardiac MRI evaluation of myocardial disease. Heart. 2016;102(18):1429–35.
- Mavrogeni SI, Sfikakis PP, Koutsogeorgopoulou L, Markousis-Mavrogenis G, Dimitroulas T, Kolovou G, Kitas GD. Cardiac tissue characterization and imaging in autoimmune rheumatic diseases. J Am Coll Cardiol Img. 2017; 10(11):1387–96.

- Collier P, Phelan D, Klein A. A test in context: myocardial strain measured by speckle-tracking echocardiography. J Am Coll Cardiol. 2017;69(8):1043–56.
- Mądry W, Karolczak MA. Physiological basis in the assessment of myocardial mechanics using speckle-tracking echocardiography 2D. Part I. J Ultrason. 2016;16(65):135–44.
- Scully PR, Bastarrika G, Moon JC, Treibel TA. Myocardial extracellular volume quantification by cardiovascular magnetic resonance and computed tomography. Curr Cardiol Rep. 2018;20(3):15.
- Mirsky I, Parmley WW. Assessment of passive elastic stiffness for isolated heart muscle and the intact heart. Circ Res. 1973;33(2):233–43.
- Janicki JS, Brower GL. The role of myocardial fibrillar collagen in ventricular remodeling and function. J Card Fail. 2002;8(6):S319–25.
- Baicu CF, Stroud JD, Livesay VA, Hapke E, Holder J, Spinale FG, Zile MR. Changes in extracellular collagen matrix alter myocardial systolic performance. Am J Phys Heart Circ Phys. 2003;284(1):H122–32.
- Narayan S, Janicki JS, Shroff SG, Pick R, Weber KT. Myocardial collagen and mechanics after preventing hypertrophy in hypertensive rats. Am J Hypertens. 1989;2(9):675–82.
- Witjas-Paalberends ER. Familial hypertrophic cardiomyopathy: an energetic story about cellular remodeling and sarcomere function. Netherlands: VU University; 2014.
- Dhillon A, Sweet W, Popovic ZB, Smedira NG, Thamilarasan M, Lytle BW, Tan C, Starling RC, Lever HM, Moravec CS, et al. Association of noninvasively measured left ventricular mechanics with in vitro muscle contractile performance: a prospective study in hypertrophic cardiomyopathy patients. J Am Heart Assoc. 2014;3(6):e001269.
- Kobayashi T, Popovic Z, Bhonsale A, Smedira NG, Tan C, Rodriguez ER, Thamilarasan M, Lytle BW, Lever HM, Desai MY. Association between septal strain rate and histopathology in symptomatic hypertrophic cardiomyopathy patients undergoing septal myectomy. Am Heart J. 2013;166(3):503–11.
- Cordero-Reyes AM, Youker K, Estep JD, Torre-Amione G, Nagueh SF. Molecular and cellular correlates of cardiac function in end-stage DCM: a study using speckle tracking echocardiography. J Am Coll Cardiol Img. 2014; 7(5):441–52.
- Her AY, Choi EY, Shim CY, Song BW, Lee S, Ha JW, Rim SJ, Hwang KC, Chang BC, Chung N. Prediction of left atrial fibrosis with speckle tracking echocardiography in mitral valve disease: a comparative study with histopathology. Korean Circ J. 2012;42(5):311–8.
- Weber KT, Janicki JS. Instantaneous force-velocity-length relations in isolated dog heart. Am J Phys Heart Circ Phys. 1977;232(3):H241–9.
- Mor-Avi V, Lang RM, Badano LP, Belohlavek M, Cardim NM, Derumeaux G, Galderisi M, Marwick T, Nagueh SF, Sengupta PP, et al. Current and evolving echocardiographic techniques for the quantitative evaluation of cardiac mechanics: ASE/EAE consensus statement on methodology and indications endorsed by the Japanese Society of Echocardiography. Eur J Echocardiogr. 2011;12(3):167–205.
- Almaas VM, Haugaa KH, Strom EH, Scott H, Dahl CP, Leren TP, Geiran OR, Endresen K, Edvardsen T, Aakhus S, et al. Increased amount of interstitial fibrosis predicts ventricular arrhythmias, and is associated with reduced myocardial septal function in patients with obstructive hypertrophic cardiomyopathy. Europace. 2013;15(9):1319–27.
- Almaas VM, Haugaa KH, Strom EH, Scott H, Smith HJ, Dahl CP, Geiran OR, Endresen K, Aakhus S, Amlie JP, et al. Noninvasive assessment of myocardial fibrosis in patients with obstructive hypertrophic cardiomyopathy. Heart. 2014;100(8):631–8.
- Cameli M, Mondillo S, Righini FM, Lisi M, Dokollari A, Lindqvist P, Maccherini M, Henein M. Left ventricular deformation and myocardial fibrosis in patients with advanced heart failure requiring transplantation. J Card Fail. 2016;22(11):901–7.
- Avila-Vanzzini N, Fritche-Salazar JF, Vazquez-Castro NM, Rivera-Lara P, Perez-Mendez O, Martinez-Herrera H, Gomez-Sanchez M, Aranda-Frausto A, Herrera-Bello H, Luna-Luna M, et al. Echocardiographic and histologic correlations in patients with severe aortic stenosis: influence of overweight and obesity. J Cardiovasc Ultrasound. 2016;24(4):303–11.
- Fabiani I, Scatena C, Mazzanti CM, Conte L, Pugliese NR, Franceschi S, Lessi F, Menicagli M, De Martino A, Pratali S, et al. Micro-RNA-21 (biomarker) and global longitudinal strain (functional marker) in detection of myocardial fibrotic burden in severe aortic valve stenosis: a pilot study. J Transl Med. 2016;14(1):248.
- 23. Park SJ, Cho SW, Kim SM, Ahn J, Carriere K, Jeong DS, Lee SC, Park SW, Choe YH, Park PW, et al. Assessment of myocardial fibrosis using

multimodality imaging in severe aortic stenosis: comparison with histologic fibrosis. J Am Coll Cardiol Img. 2019;12(1):109–19.

- Escher F, Kasner M, Kühl U, Heymer J, Wilkenshoff U, Tschöpe C, Schultheiss H-P. New Echocardiographic Findings Correlate with Intramyocardial Inflammation in Endomyocardial Biopsies of Patients with Acute Myocarditis and Inflammatory Cardiomyopathy. *Mediators Inflamm.* 2013;2013:9.
- Kasner M, Sinning D, Escher F, Lassner D, Kuhl U, Schultheiss HP, Tschope C. The utility of speckle tracking imaging in the diagnostic of acute myocarditis, as proven by endomyocardial biopsy. Int J Cardiol. 2013;168(3): 3023–4.
- Almaas VM, Leren IS, Saberniak J, Hasselberg NE, Edvardsen T, Haland TF, Haugaa KH, Hopp E. Strain echocardiography is related to fibrosis and ventricular arrhythmias in hypertrophic cardiomyopathy. Eur Heart J Cardiovasc Imaging. 2016;17(6):613–21.
- Buss SJ, Emami M, Mereles D, Korosoglou G, Kristen AV, Voss A, Schellberg D, Zugck C, Galuschky C, Giannitsis E. Longitudinal left ventricular function for prediction of survival in systemic light-chain amyloidosis: incremental value compared with clinical and biochemical markers. J Am Coll Cardiol. 2012;60(12):1067–76.
- Mehta P, Chapel DB, Goyal N, Yu DB, Mor-Avi V, Narang A, Addetia K, Sarswat N, Lang RM, Husain AN, et al. A histopathologic schema to quantify the burden of cardiac amyloidosis: relationship with survival and echocardiographic parameters. Echocardiography. 2019;36(2):285–91.
- Weidemann F, Rummey C, Bijnens B, Stork S, Jasaityte R, Dhooge J, Baltabaeva A, Sutherland G, Schulz JB, Meier T, et al. The heart in Friedreich ataxia: definition of cardiomyopathy, disease severity, and correlation with neurological symptoms. Circulation. 2012;125(13):1626–34.
- Kramer J, Niemann M, Liu D, Hu K, Machann W, Beer M, Wanner C, Ertl G, Weidemann F. Two-dimensional speckle tracking as a non-invasive tool for identification of myocardial fibrosis in Fabry disease. Eur Heart J. 2013;34(21):1587–96.
- Varnava A, Elliott P, Sharma S, McKenna W, Davies M. Hypertrophic cardiomyopathy: the interrelation of disarray, fibrosis, and small vessel disease. Heart. 2000;84(5):476–82.
- Thum T, Gross C, Fiedler J, Fischer T, Kissler S, Bussen M, Galuppo P, Just S, Rottbauer W, Frantz S, et al. MicroRNA-21 contributes to myocardial disease by stimulating MAP kinase signalling in fibroblasts. Nature. 2008;456(7224): 980–4.
- Phelan D, Collier P, Thavendiranathan P, Popovic ZB, Hanna M, Plana JC, Marwick TH, Thomas JD. Relative apical sparing of longitudinal strain using two-dimensional speckle-tracking echocardiography is both sensitive and specific for the diagnosis of cardiac amyloidosis. Heart. 2012;98(19):1442–8.
- Pagourelias ED, Mirea O, Duchenne J, Van Cleemput J, Delforge M, Bogaert J, Kuznetsova T, Voigt JU. Echo parameters for differential diagnosis in cardiac amyloidosis: a head-to-head comparison of deformation and nondeformation parameters. Circ Cardiovasc Imaging. 2017;10(3):e005588.
- Di Gesaro G, Tortorici E, Bellavia D, Licata P, Chiarello G, Liotta R, Scardulla C, Clemenza F. Cardiac sarcoidosis: matching speckle tracking echocardiography to macroscopic ventricular pathology (a case report). Int J Cardiol. 2016;203:753–6.
- Goette A, Kalman JM, Aguinaga L, Akar J, Cabrera JA, Chen SA, Chugh SS, Corradi D, D'Avila A, Dobrev D, et al. EHRA/HRS/APHRS/SOLAECE expert consensus on atrial cardiomyopathies: definition, characterization, and clinical implication. Europace. 2016;18(10):1455–90.
- 37. Badano LP, Kolias TJ, Muraru D, Abraham TP, Aurigemma G, Edvardsen T, D'Hooge J, Donal E, Fraser AG, Marwick T, et al. Standardization of left atrial, right ventricular, and right atrial deformation imaging using twodimensional speckle tracking echocardiography: a consensus document of the EACVI/ASE/industry task Force to standardize deformation imaging. Eur Heart J Cardiovasc Imaging. 2018;19(6):591–600.
- 38. Cameli M, Lisi M, Righini FM, Massoni A, Natali BM, Focardi M, Tacchini D, Geyer A, Curci V, Di Tommaso C, et al. Usefulness of atrial deformation analysis to predict left atrial fibrosis and endocardial thickness in patients undergoing mitral valve operations for severe mitral regurgitation secondary to mitral valve prolapse. Am J Cardiol. 2013;111(4):595–601.
- Milunski MR, Mohr GA, Pérez JE, Vered Z, Wear KA, Gessler CJ, Sobel BE, Miller JG, Wickline SA. Ultrasonic tissue characterization with integrated backscatter. Acute myocardial ischemia, reperfusion, and stunned myocardium in patients. *Circulation*. 1989;80(3):491.
- Picano E, Pelosi G, Marzilli M, Lattanzi F, Benassi A, Landini L, L'Abbate A. In vivo quantitative ultrasonic evaluation of myocardial fibrosis in humans. Circulation. 1990;81(1):58–64.

- Mizuno R, Fujimoto S, Saito Y, Nakamura S. Non-invasive quantitation of myocardial fibrosis using combined tissue harmonic imaging and integrated backscatter analysis in dilated cardiomyopathy. Cardiology. 2007; 108(1):11–7.
- Di Bello V, Giorgi D, Viacava P, Enrica T, Nardi C, Palagi C, Grazia Delle Donne M, Verunelli F, Mariani MA, Grandjean J, et al. severe aortic stenosis and myocardial function: diagnostic and prognostic usefulness of ultrasonic integrated backscatter analysis. Circulation. 2004;110(7):849–55.
- Mizuno R, Fujimoto S, Yamaji K, Yutani C, Hashimoto T, Nakamura S. Myocardial ultrasonic tissue characterization for estimating histological abnormalities in hypertrophic cardiomyopathy: comparison with endomyocardial biopsy findings. Cardiology. 2001;96(1):16–23.
- 44. Kubota T, Kawasaki M, Takasugi N, Takeyama U, Ishihara Y, Okubo M, Yamaki T, Ojio S, Aoyama T, Arai M, et al. Evaluation of left atrial degeneration for the prediction of atrial fibrillation: usefulness of integrated backscatter transesophageal echocardiography. J Am Coll Cardiol Img. 2009;2(9):1039–47.
- Prior DL, Somaratne JB, Jenkins AJ, Yii M, Newcomb AE, Schalkwijk CG, Black MJ, Kelly DJ, Campbell DJ. Calibrated integrated backscatter and myocardial fibrosis in patients undergoing cardiac surgery. Open Heart. 2015;2(1): e000278.
- Park SM, Kim YH, Ahn CM, Hong SJ, Lim DS, Shim WJ. Relationship between ultrasonic tissue characterization and myocardial deformation for prediction of left ventricular reverse remodelling in non-ischaemic dilated cardiomyopathy. Eur J Echocardiogr. 2011;12(12):887–94.
- Krittanawong C, Tunhasiriwet A, Zhang H, Wang Z, Aydar M, Kitai T. Deep learning with unsupervised feature in echocardiographic imaging. J Am Coll Cardiol. 2017;69(16):2100–1.
- Narula S, Shameer K, Salem Omar AM, Dudley JT, Sengupta PP. Machinelearning algorithms to Automate morphological and functional assessments in 2D echocardiography. J Am Coll Cardiol. 2016;68(21):2287–95.
- Negishi T, Negishi K, Thavendiranathan P, Cho GY, Popescu BA, Vinereanu D, Kurosawa K, Penicka M, Marwick TH, Investigators S. Effect of experience and training on the concordance and precision of strain measurements. J Am Coll Cardiol Img. 2017;10(5):518–22.
- Mirea O, Pagourelias ED, Duchenne J, Bogaert J, Thomas JD, Badano LP, Voigt JU, Force EA-A-IST. Intervendor differences in the accuracy of detecting regional functional abnormalities: a report from the EACVI-ASE strain standardization task Force. J Am Coll Cardiol Img. 2018;11(1):25–34.
- Mirea O, Pagourelias ED, Duchenne J, Bogaert J, Thomas JD, Badano LP, Voigt JU, Force EA-A-IST. Variability and reproducibility of segmental longitudinal strain measurement: a report from the EACVI-ASE strain standardization task Force. J Am Coll Cardiol Img. 2018;11(1):15–24.
- Weidemann F, Niemann M, Herrmann S, Kung M, Stork S, Waller C, Beer M, Breunig F, Wanner C, Voelker W, et al. A new echocardiographic approach for the detection of non-ischaemic fibrosis in hypertrophic myocardium. Eur Heart J. 2007;28(24):3020–6.
- 53. Whalley GA. Surrogate survival: Battle between left ventricular ejection fraction and global longitudinal strain. J Am Coll Cardiol Img. 2017.
- Kwon DH, Smedira NG, Rodriguez ER, Tan C, Setser R, Thamilarasan M, Lytle BW, Lever HM, Desai MY. Cardiac magnetic resonance detection of myocardial scarring in hypertrophic cardiomyopathy: correlation with histopathology and prevalence of ventricular tachycardia. J Am Coll Cardiol. 2009;54(3):242–9.
- Elliott P, McKenna WJ. Hypertrophic cardiomyopathy. Lancet. 2004; 363(9424):1881–91.

#### **Publisher's Note**

Springer Nature remains neutral with regard to jurisdictional claims in published maps and institutional affiliations.

#### Ready to submit your research? Choose BMC and benefit from:

- fast, convenient online submission
- thorough peer review by experienced researchers in your field
- rapid publication on acceptance
- support for research data, including large and complex data types
- gold Open Access which fosters wider collaboration and increased citations
- maximum visibility for your research: over 100M website views per year

#### At BMC, research is always in progress.

Learn more biomedcentral.com/submissions

